メタクリル酸ブチルのラットを用いた吸入によるがん原性試験報告書

試験番号：0849

PHOTOGRAPHS



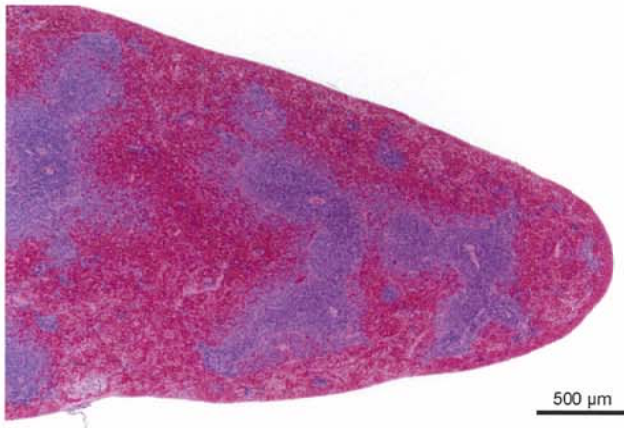

Photograph 1
Spleen: Normal
Rat, Male, control, Animal No. 0849-1014 (H&E)



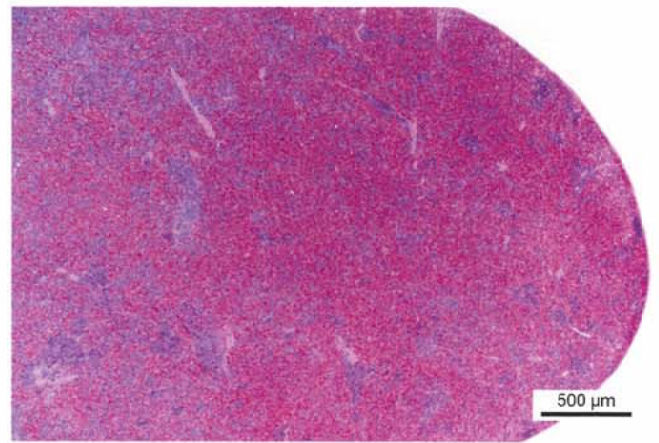

Photograph 2
Spleen: Mononuclear cell leukemia
Rat, Male, 500 ppm, Animal No. 0849-1301 (H&E)



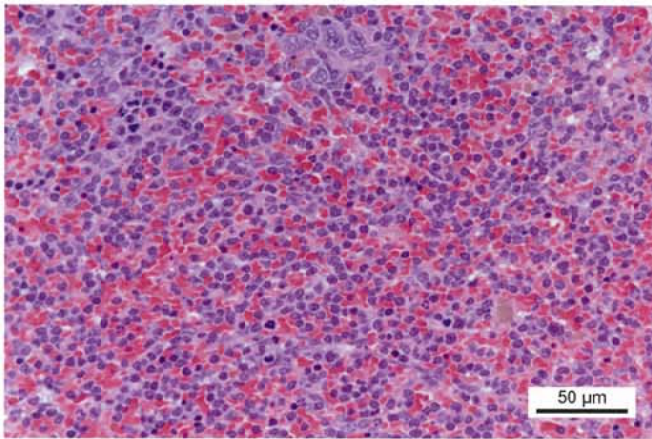

Photograph 3
High magnification of photograph 2



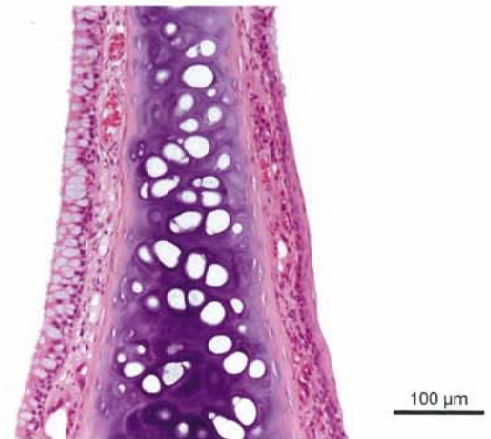

Photograph 4
Nasal cavity: Squamous cell metaplasia of respiratory epithelium (right)
Rat, Male, 500 ppm, Animal No. 0849-1346 (H&E)



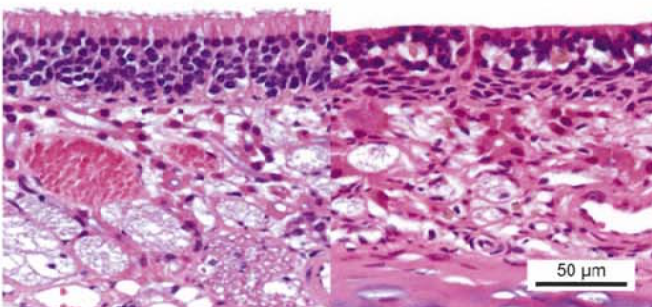

Photograph 5
Nasal cavity (level 2): Atrophy and basal cell hyperplasia of olfactory epithelium (right)
Rat, Male, 500 ppm, Animal No. 0849-1325 (H&E)
Normal olfactory epithelium (left)
Rat, Male, control, Animal No. 0849-1026 (H&E)



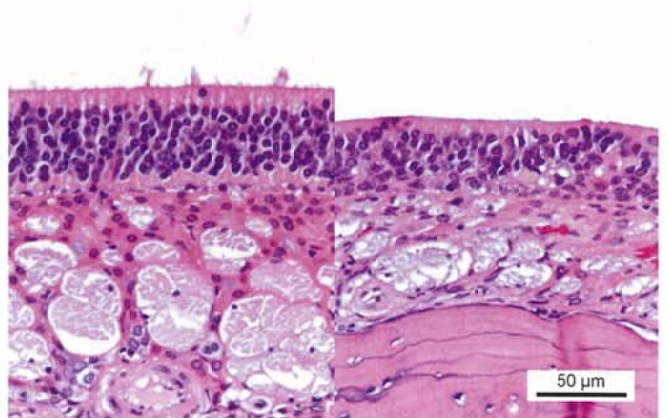

Photograph 6
Nasal cavity (level 3): Regeneration of olfactory epithelium (right)
Rat, Male, 500 ppm, Animal No. 0849-1350 (H&E)
Normal olfactory epithelium (left)
Rat, Male, control, Animal No. 0849-1005 (H&E)