アクリル酸メチルのラットを用いた吸入によるがん原性試験報告書

試験番号：0831

PHOTOGRAPHS



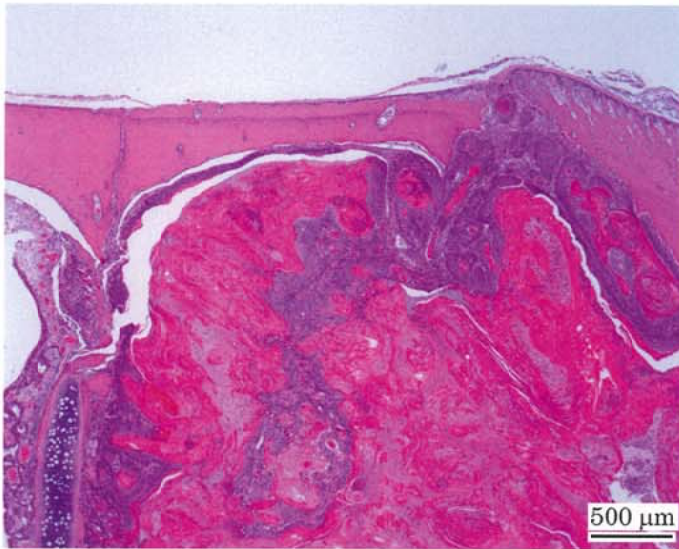

Photograph 1
Nasal cavity (level 1): Squamous cell carcinoma
Rat, male, 160 ppm, Animal No. 0831- 1341 (H&E)



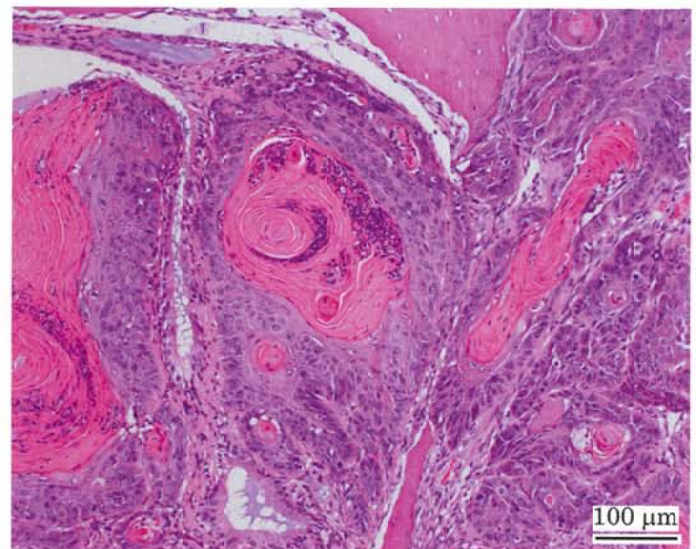

Photograph 2
Nasal cavity (level 1): High magnification of Photograph 1
Rat, male, 160 ppm, Animal No. 0831- 1341 (H&E)



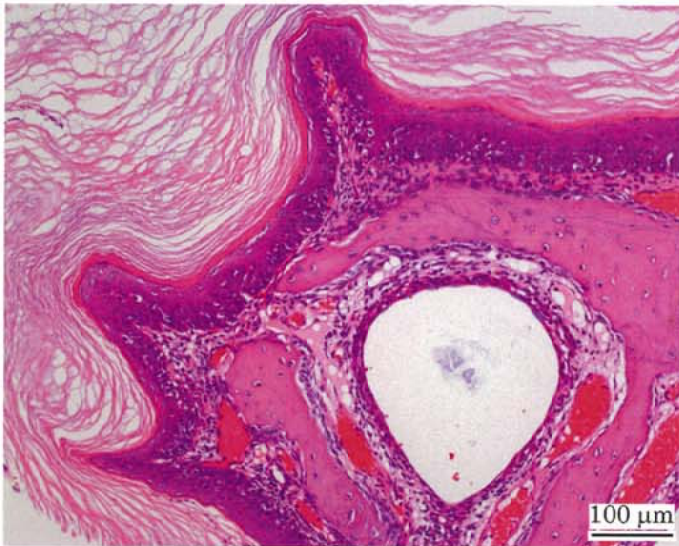

Photograph 3
Nasal cavity (level 1): Squamous cell hyperplasia
Rat, male, 160 ppm, Animal No. 0831- 1310 (H&E)



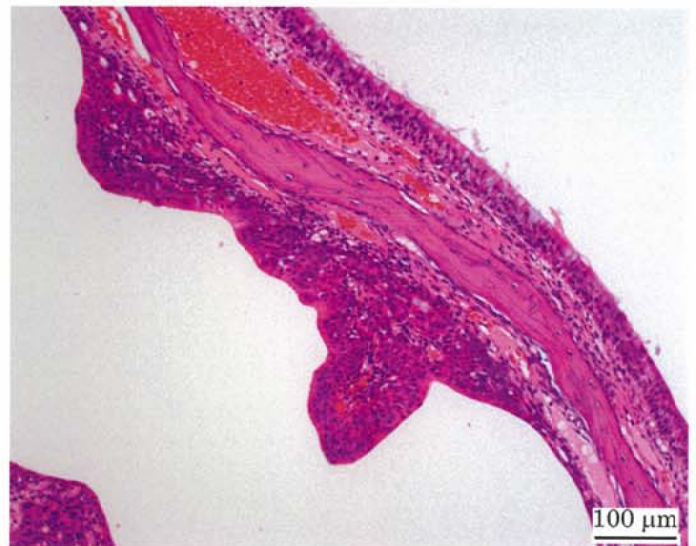

Photograph 4
Nasal cavity (level 1): Hyperplasia of transitional epithelium
Rat, male, 160 ppm, Animal No. 0831- 1305 (H&E)



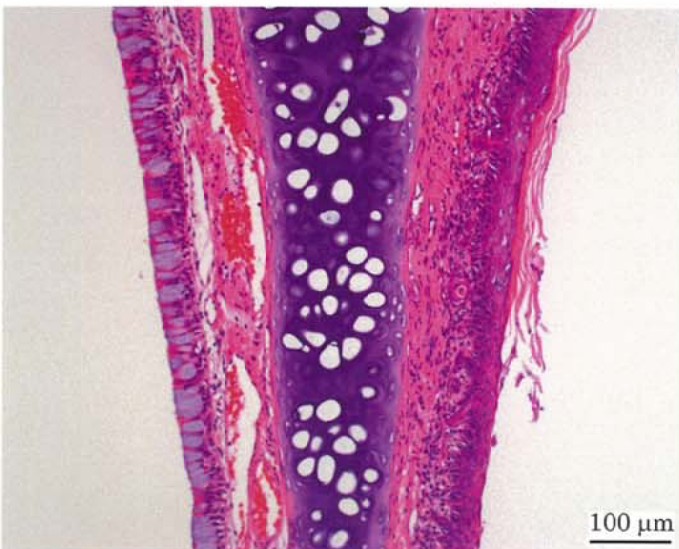

Photograph 5
Nasal cavity (level 1): Squamous metaplasia of respiratory
epithelium (right)
Rat, male, 160 ppm, Animal No. 0831- 1342 (H&E)



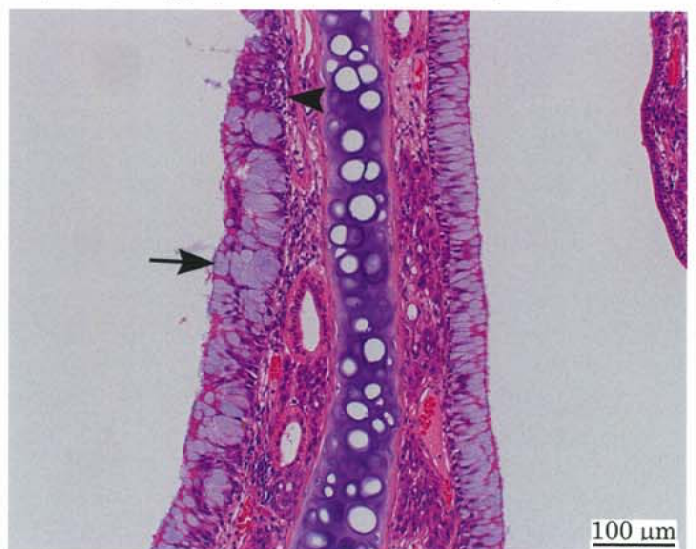

Photograph 6
Nasal cavity (level 1): Goblet cell hyperplasia (arrow),
inflammation (arrowhead) of respiratory epithelium
Rat, male, 80 ppm, Animal No. 0831- 1222 (H&E)



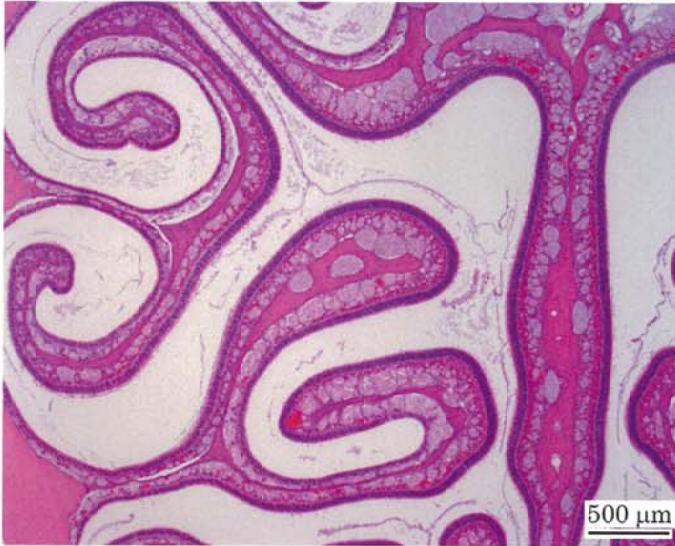

Photograph 7
Nasal cavity (level 3, ethmoturbinates): Normal
Rat, male, control, Animal No. 0831- 1002 (H&E)



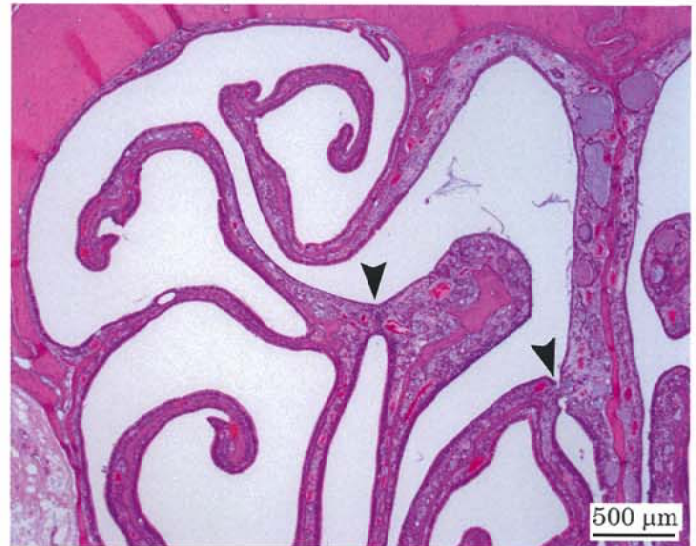

Photograph 8
Nasal cavity (level 3): Adhesion (arrowheads)
Rat, male, 160 ppm, Animal No. 0831- 1304 (H&E)



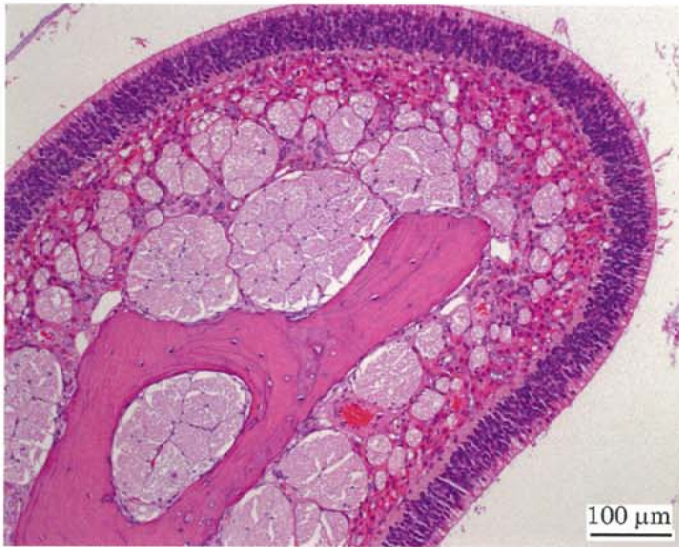

Photograph 9
Nasal cavity (olfactory epithelium): Normal
Rat, male, control, Animal No. 0831- 1002 (H&E)



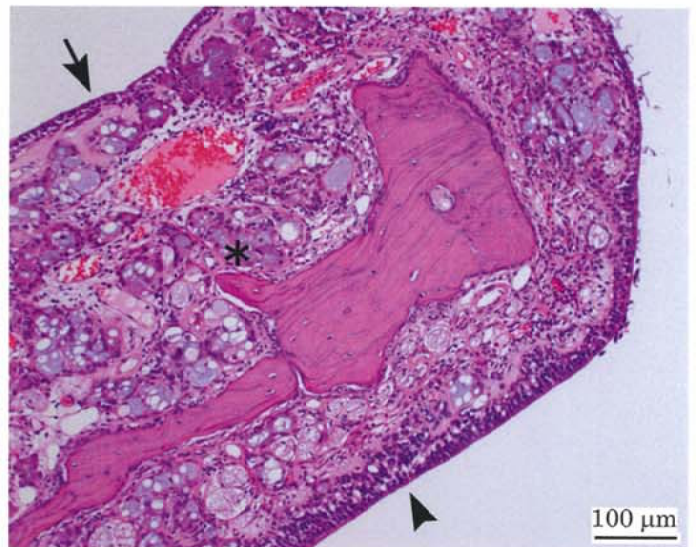

Photograph 10
Nasal cavity: Degeneration of gland (asterisk), Atrophy (arrow)
and regeneration (arrowhead) of olfactory epithelium
Rat, male, 160 ppm, Animal No. 0831- 1304 (H&E)



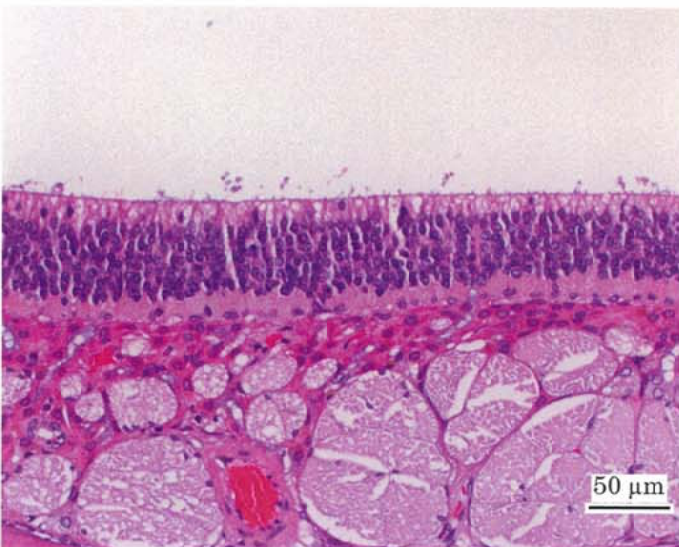

Photograph 11
Nasal cavity (olfactory epithelium): Normal
Rat, male, control, Animal No. 0831- 1002 (H&E)



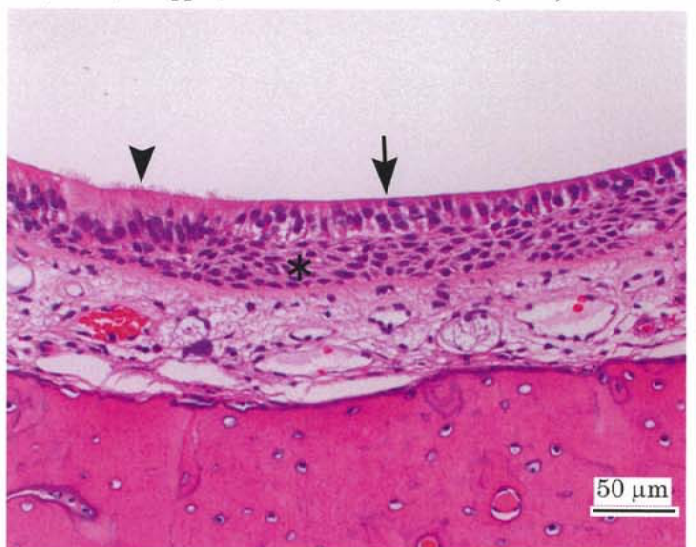

Photograph 12
Nasal cavity: Basal cell hyperplasia (asterisk), atrophy (arrow),
respiratory metaplasia (arrowhead) of olfactory epithelium
Rat, male, 80 ppm, Animal No. 0831- 1220 (H&E)