

メチルアミンのラットを用いた吸入によるがん原性試験報告書

試験番号：0731

# PHOTOGRAPHS



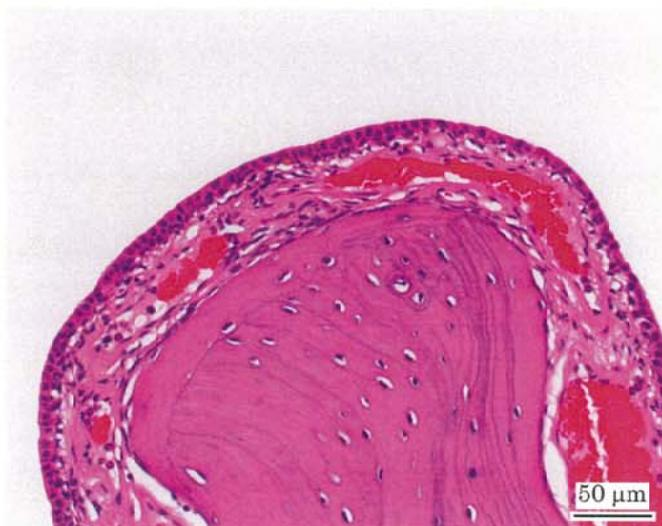

Photograph 1  
Nasal cavity (Level 1): Normal, respiratory (transitional) epithelium  
Rat, Male, Control, Animal No. 0731-1002 (H&E)



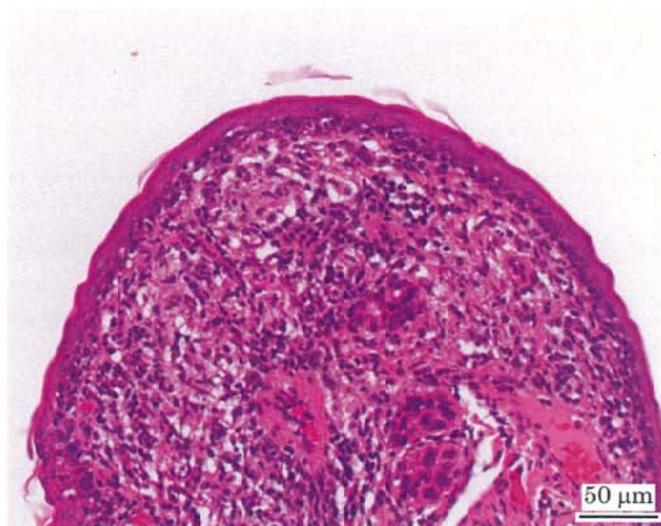

Photograph 2  
Nasal cavity (Level 1): Squamous cell metaplasia and inflammation of respiratory (transitional) epithelium  
Rat, Male, 80 ppm, Animal No. 0731-1316 (H&E)



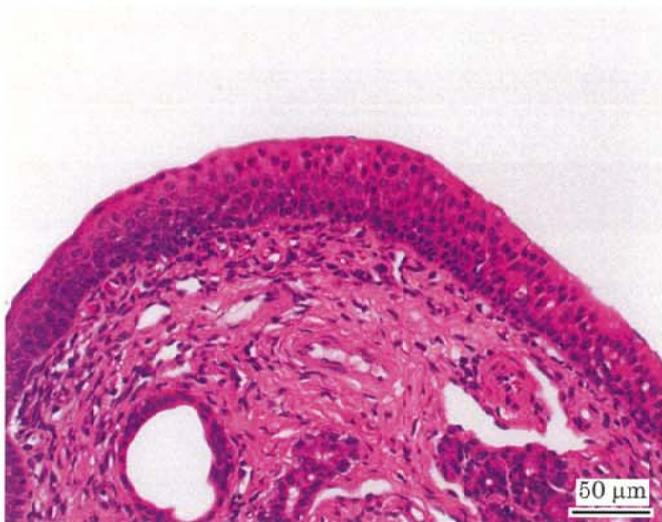

Photograph 3  
Nasal cavity (Level 1): Hyperplasia of transitional epithelium  
Rat, Male, 80 ppm, Animal No. 0731-1316 (H&E)



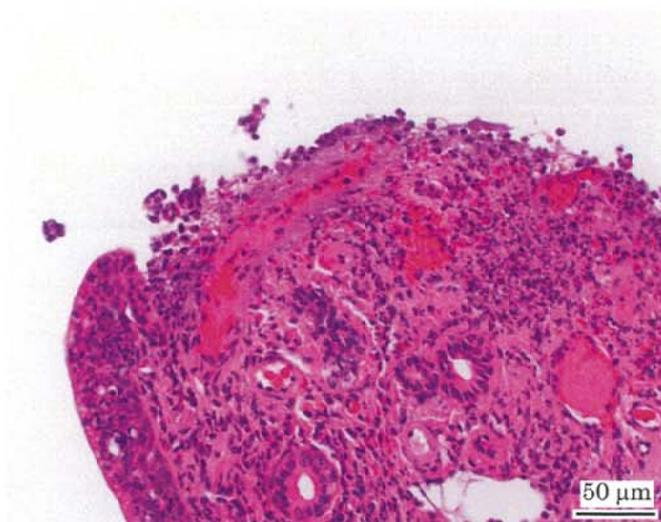

Photograph 4  
Nasal cavity (Level 1): Ulcer of respiratory (transitional) epithelium  
Rat, Female, 80 ppm, Animal No. 0731-2343 (H&E)