

3-アミノフェノールのラットを用いた
経口投与によるがん原性試験（混水試験）報告書

試験番号：0711

PHOTOGRAPHS



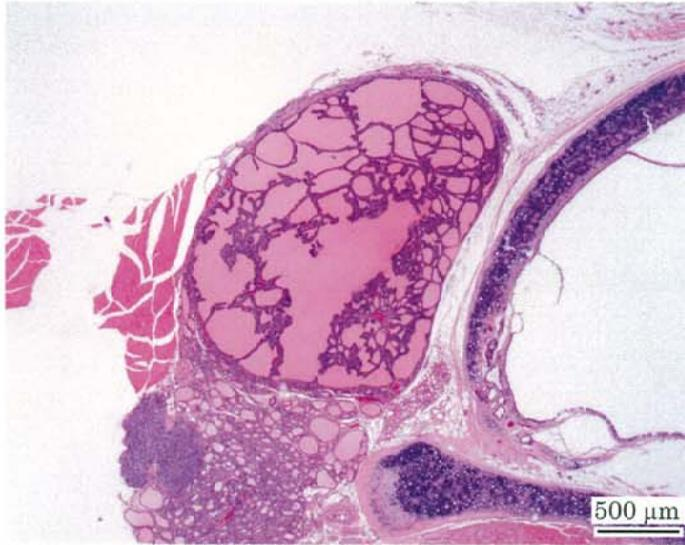

Photograph 1
Thyroid: Follicular adenoma
Rat, Male, 1250 ppm, Animal No. 0711-1230 (H&E)



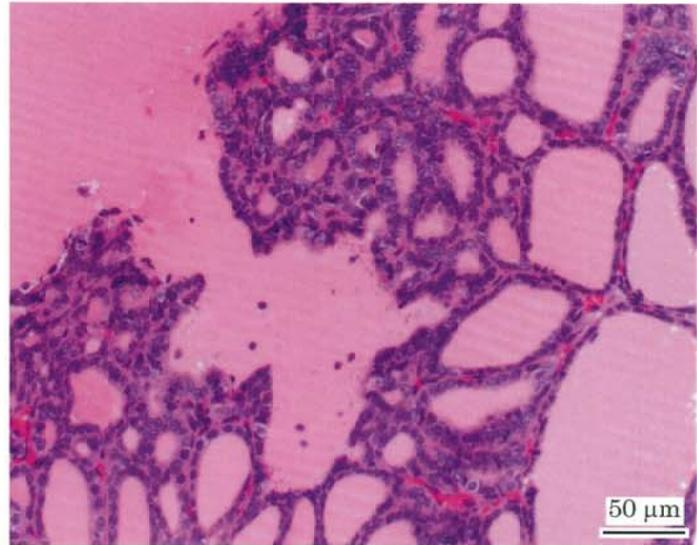

Photograph 2
Thyroid: Follicular adenoma
Rat, Male, 1250 ppm, Animal No. 0711-1230 (H&E)



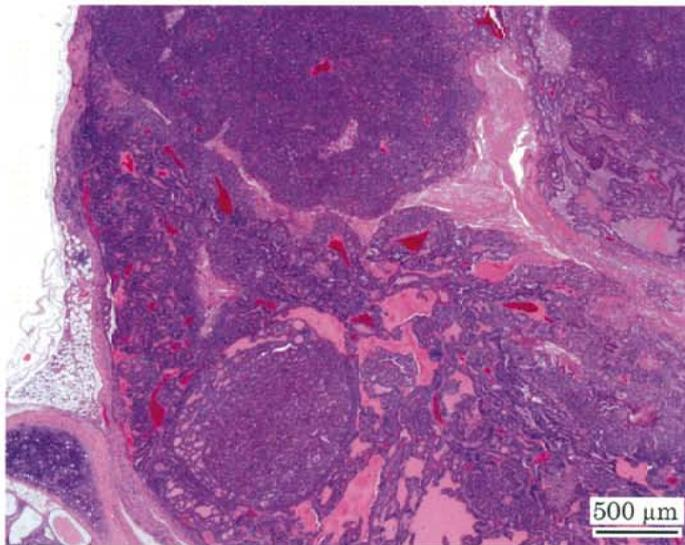

Photograph 3
Thyroid: Follicular adenocarcinoma
Rat, Male, 2500 ppm, Animal No. 0711-1328 (H&E)



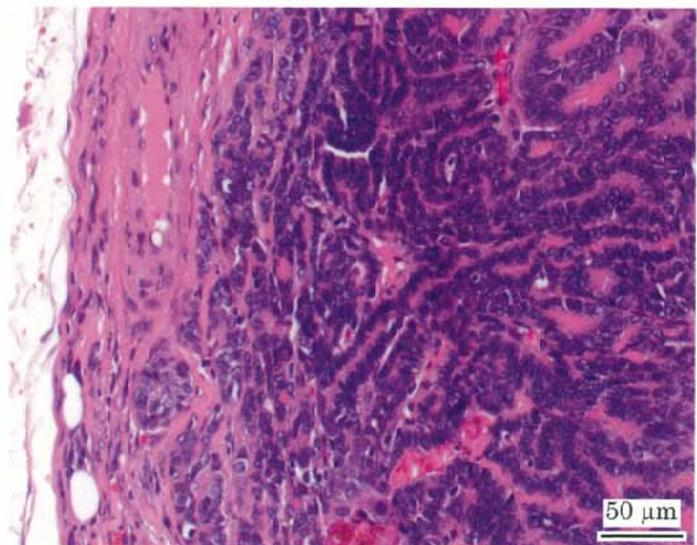

Photograph 4
Thyroid: Follicular adenocarcinoma
Rat, Male, 2500 ppm, Animal No. 0711-1328(H&E)



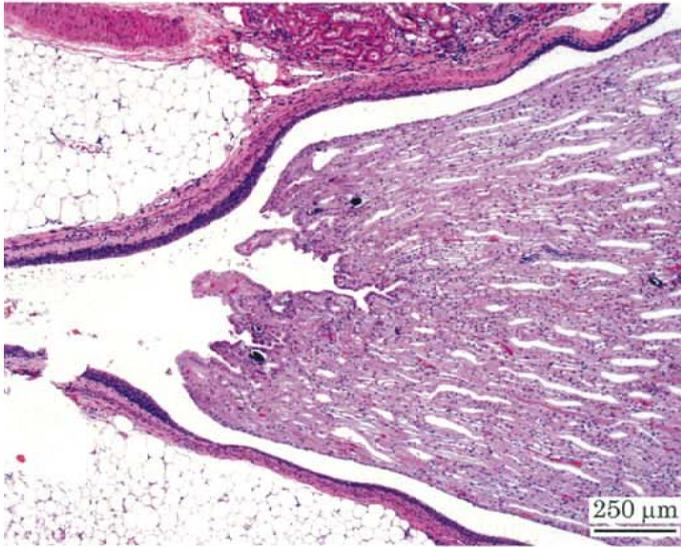

Photograph 5
Kidney: Papillary necrosis
Rat, Female, 2500 ppm, Animal No. 0711-2348 (H&E)



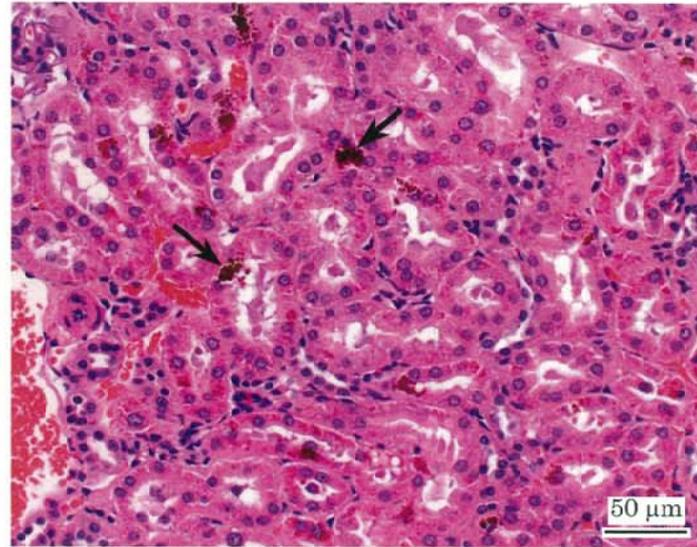

Photograph 6
Kidney: Deposit of brown pigment (Arrows)
Rat, Female, 2500 ppm, Animal No. 0711-2314 (H&E)



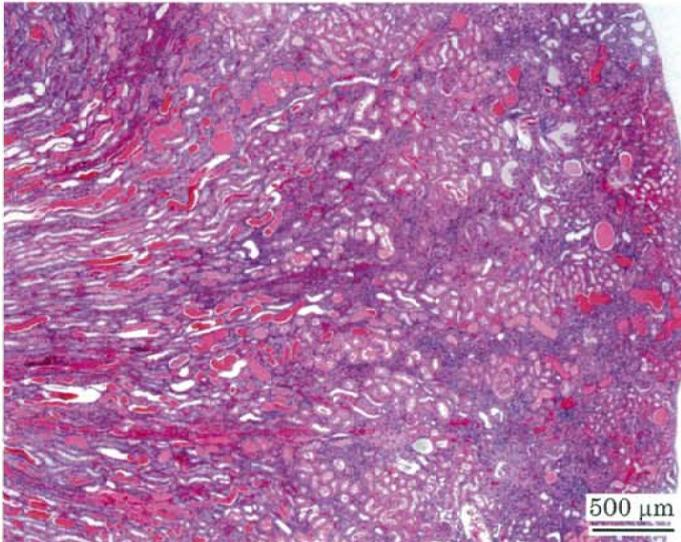

Photograph 7
Kidney: Chronic nephropathy
Rat, Male, 2500 ppm, Animal No. 0711-1331 (H&E)



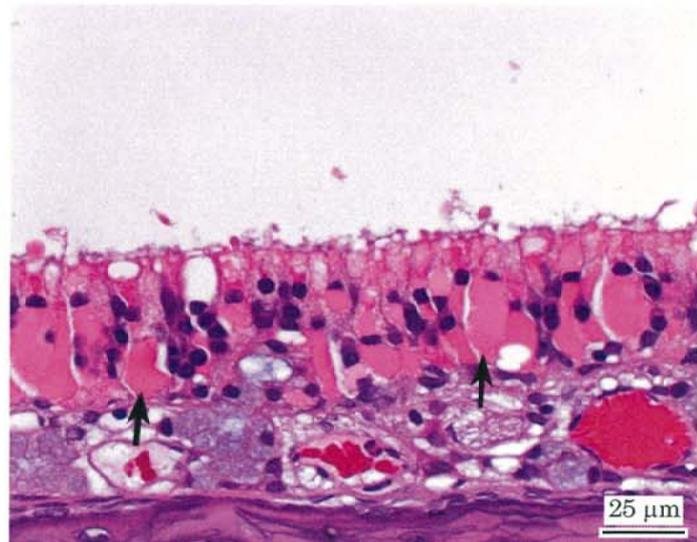

Photograph 8
Nasal cavity: Eosinophilic change: olfactory epithelium (Arrows)
Rat, Female, 2500 ppm, Animal No. 0711-2302 (H&E)