2,4-ペンタンジオンのマウスを用いた  
吸入によるがん原性試験報告書

試験番号：0676

# PHOTOGRAPHS



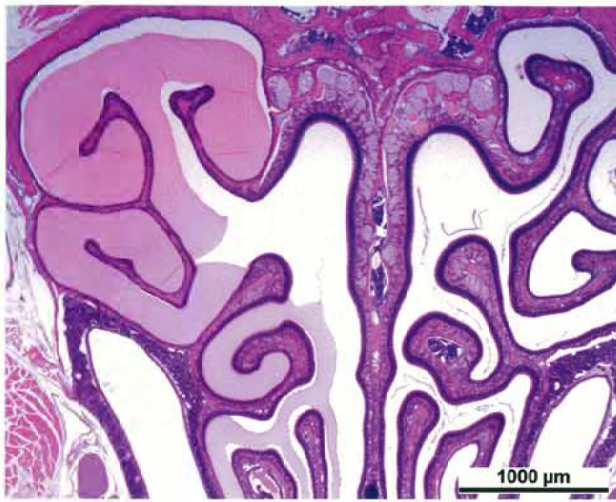

Photograph 1  
Nasal cavity (Level 3): Exudate  
Mouse, Male, 100 ppm, Animal No. 0676-1141 (H&E)



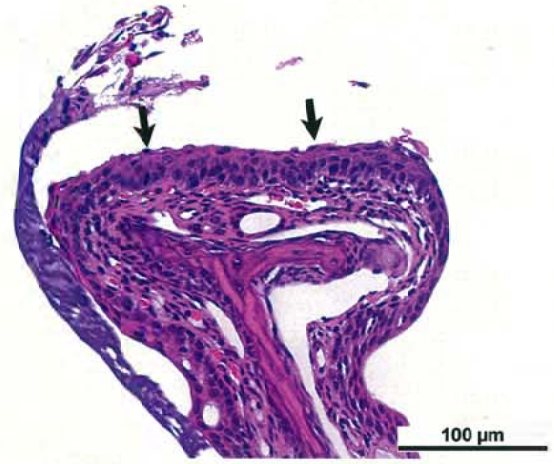

Photograph 2  
Nasal cavity (Level 1): Squamous metaplasia (arrows) of the respiratory epithelium  
Mouse, Female, 400 ppm, Animal No. 0676-2314 (H&E)



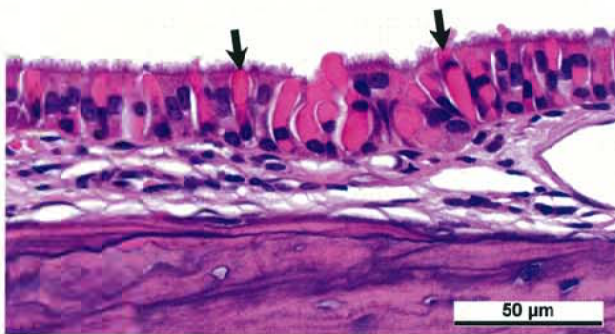

Photograph 3  
Nasal cavity (Level 1): Eosinophilic change (arrows) of the respiratory epithelium  
Mouse, Male, 200 ppm, Animal No. 0676-1202 (H&E)



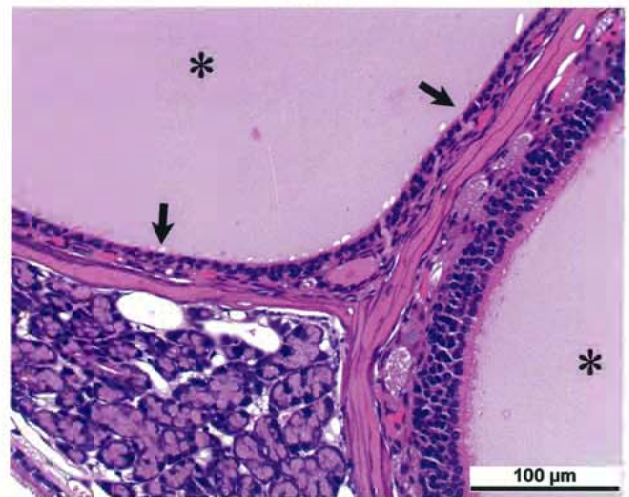

Photograph 4  
Nasal cavity (Level 3): Atrophy of the olfactory epithelium (arrows) and exudate (\*)  
Mouse, Male, 100 ppm, Animal No. 0676-1141 (H&E)



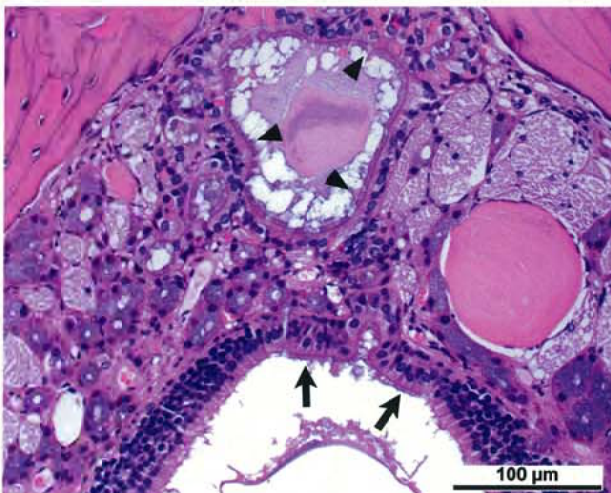

Photograph 5  
Nasal cavity (Level 3): Respiratory metaplasia of the olfactory epithelium (arrows) and gland (arrowheads)  
Mouse, Female, 400 ppm, Animal No. 0676-2314 (H&E)



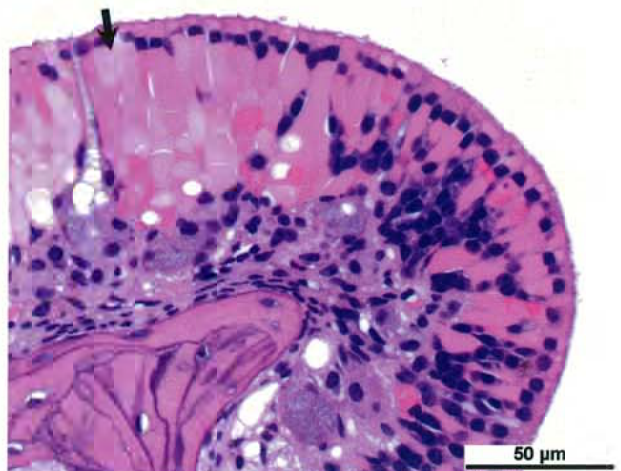

Photograph 6  
Nasal cavity (Level 3): Eosinophilic change of the olfactory epithelium (arrow)  
Mouse, Female, 400 ppm, Animal No. 0676-2344 (H&E)