2,4-ペンタンジオンのラットを用いた
吸入によるがん原性試験報告書

試験番号：0675

PHOTOGRAPHS



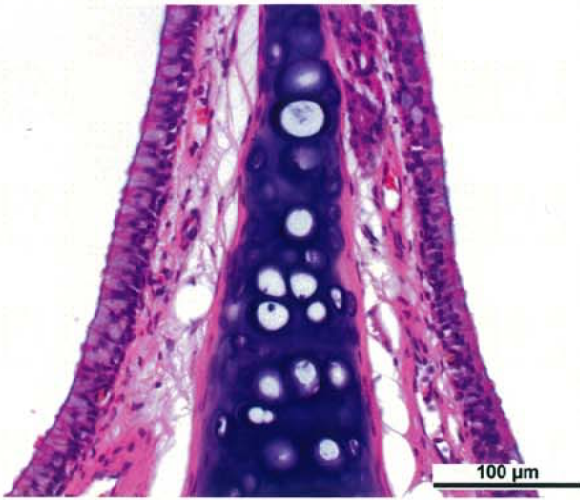

Photograph 1
Nasal cavity (Level 1): Normal (respiratory epithelium)
Rat, Female, Control, Animal No. 0675-2035 (H&E)



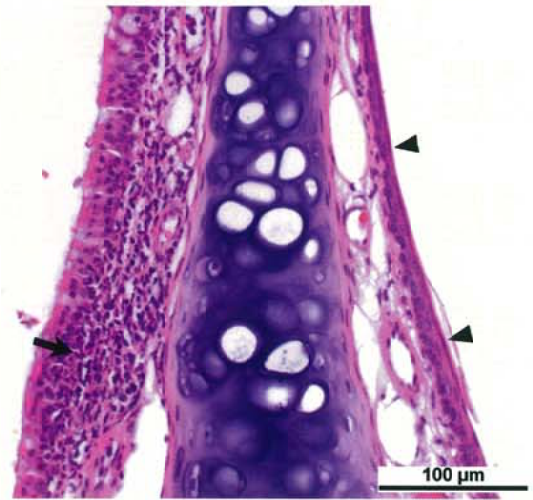

Photograph 2
Nasal cavity (Level 1): Squamous metaplasia (arrowheads) of
the respiratory epithelium and inflammation (arrow)
Rat, Female, 400ppm, Animal No. 0675-2303 (H&E)



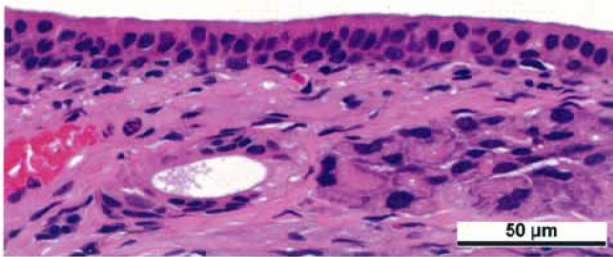

Photograph 3
Nasal cavity (Level 1): Normal (transitional epithelium)
Rat, Male, Control, Animal No. 0675-1003 (H&E)



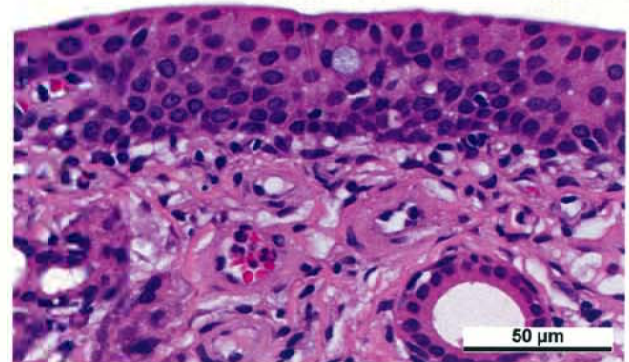

Photograph 4
Nasal cavity (Level 1): Hyperplasia of the transitional
epithelium
Rat, Male, 400ppm, Animal No. 0675-1320 (H&E)



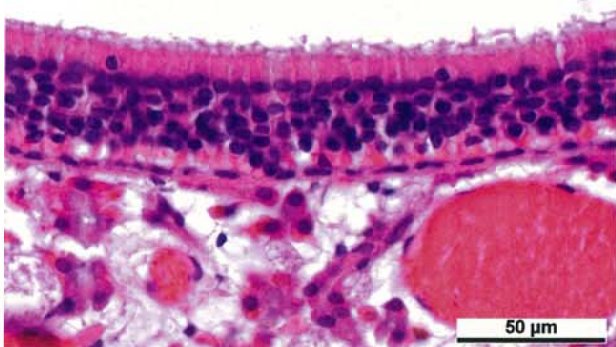

Photograph 5
Nasal cavity (Level 2): Normal (olfactory epithelium)
Rat, Female, Control, Animal No. 0675-2030 (H&E)



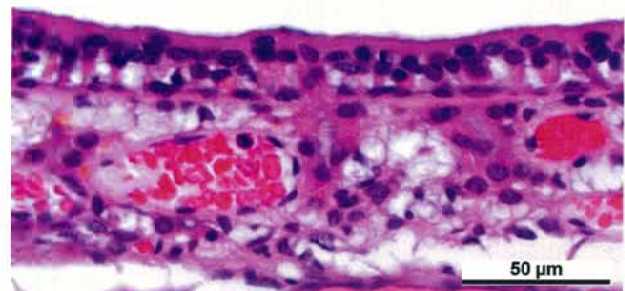

Photograph 6
Nasal cavity (Level 2): Atrophy of the olfactory epithelium
Rat, Female, 400ppm, Animal No. 0675-2307 (H&E)