1,2-ジクロロプロパンのラットを用いた  
吸入によるがん原性試験報告書

試験番号：0457

PHOTOGRAPHS



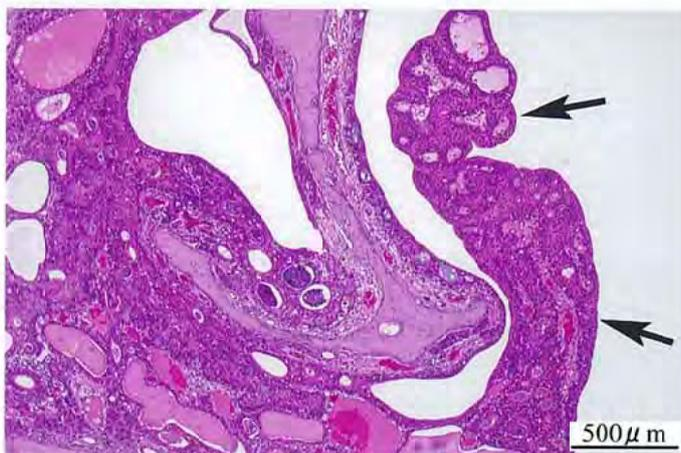

Photograph 1  
Nasal cavity: Squamous cell papilloma (Arrows)  
Rat, Female, 500 ppm, Animal No. 0457-2303 (H&E)



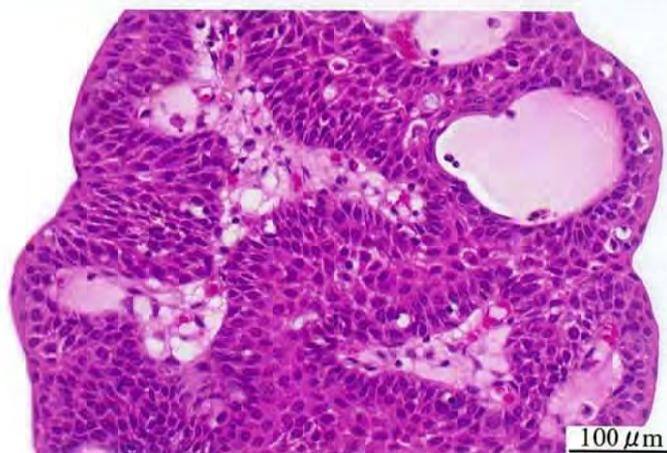

Photograph 2  
Nasal cavity: Squamous cell papilloma  
Higher magnification of photograph 1.  
Rat, Female, 500 ppm, Animal No. 0457-2303 (H&E)



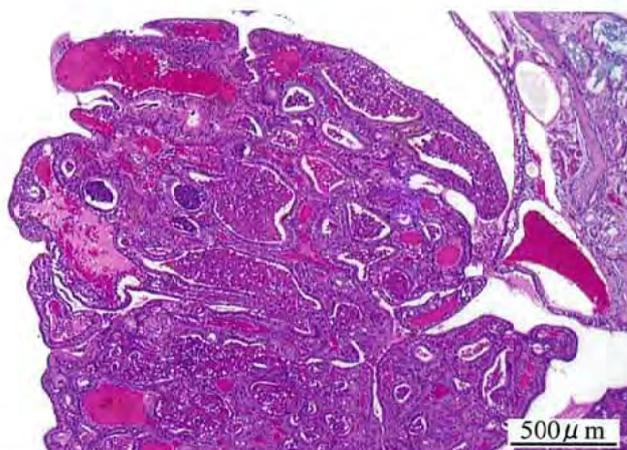

Photograph 3  
Nasal cavity: Adenoma  
Rat, Male, 200 ppm, Animal No. 0457-1210 (H&E)



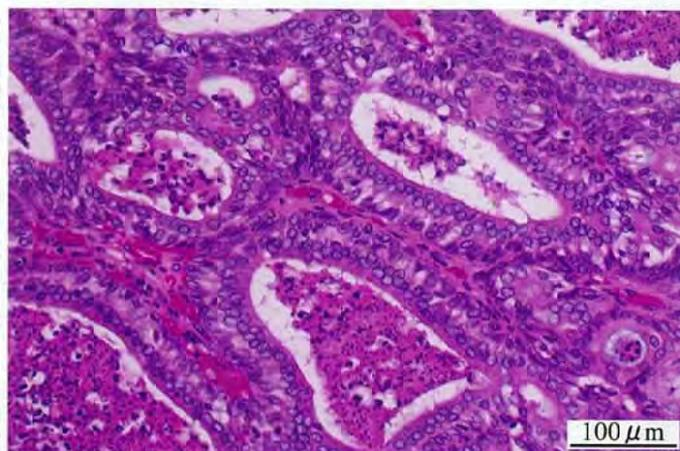

Photograph 4  
Nasal cavity: Adenoma  
Higher magnification of photograph 3.  
Rat, Male, 200 ppm, Animal No. 0457-1210 (H&E)



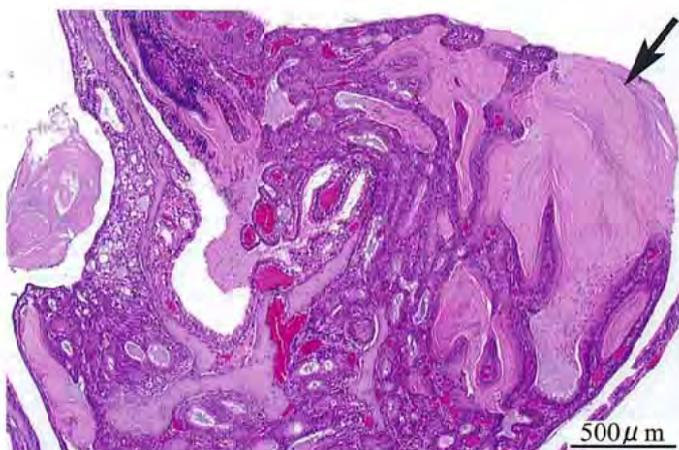

Photograph 5  
Nasal cavity: Adenoacanthoma (Arrow)  
Rat, Male, 500 ppm, Animal No. 0457-1302 (H&E)



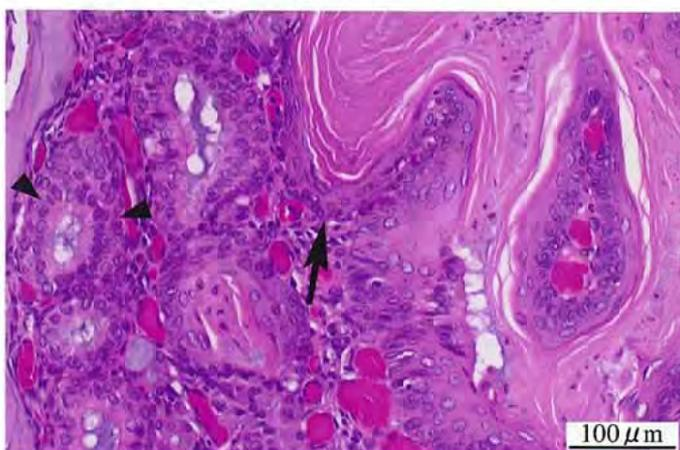

Photograph 6  
Nasal cavity: Adenoacanthoma  
Higher magnification of photograph 5.  
Glandular structures (arrowheads) and keratinizing squamous epithelium (arrow) are noted.  
Rat, Male, 500 ppm, Animal No. 0457-1302 (H&E)



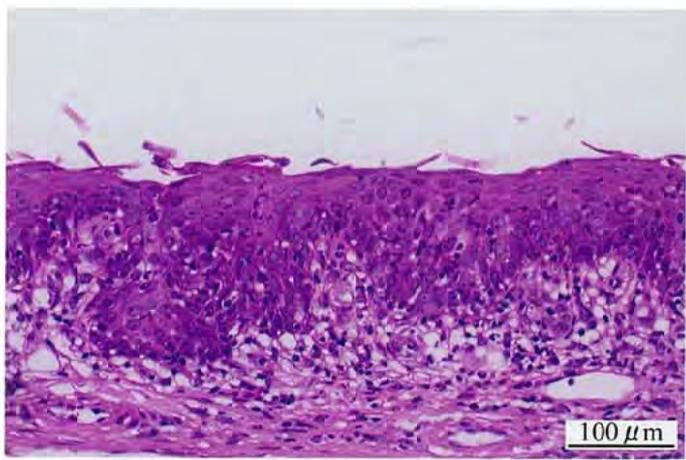

Photograph 7  
Nasal cavity: Squamous cell hyperplasia  
Rat, Male, 200 ppm, Animal No. 0457-1205 (H&E)



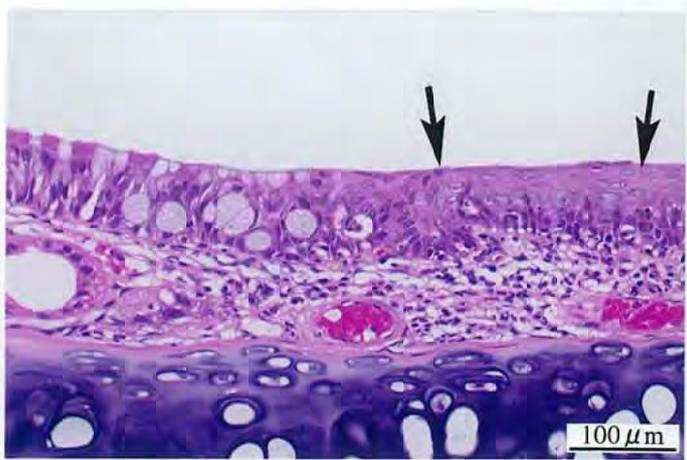

Photograph 8  
Nasal cavity: Squamous metaplasia of respiratory epithelium (Arrows)  
Rat, Male, 200 ppm, Animal No. 0457-1202 (H&E)



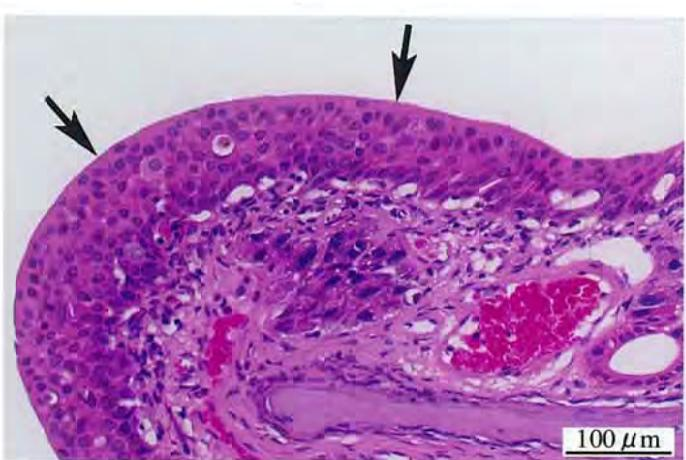

Photograph 9  
Nasal cavity: Transitional cell hyperplasia (Arrows)  
Rat, Male, 500 ppm, Animal No. 0457-1305 (H&E)



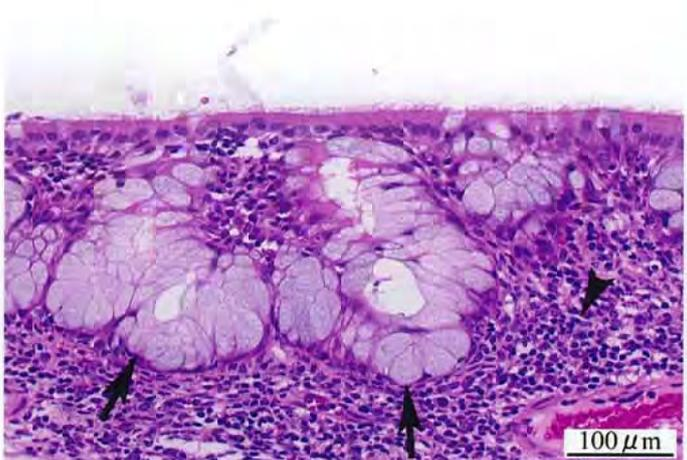

Photograph 10  
Nasal cavity: Goblet cell hyperplasia (Arrows) and inflammation of respiratory epithelium (Arrowhead)  
Rat, Male, 500 ppm, Animal No. 0457-1330 (H&E)



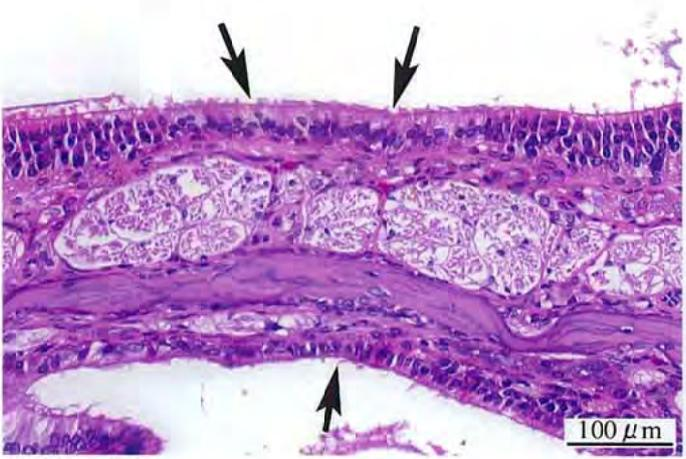

Photograph 11  
Nasal cavity: Respiratory metaplasia of olfactory epithelium (Arrows)  
Rat, Male, 80 ppm, Animal No. 0457-1128 (H&E)



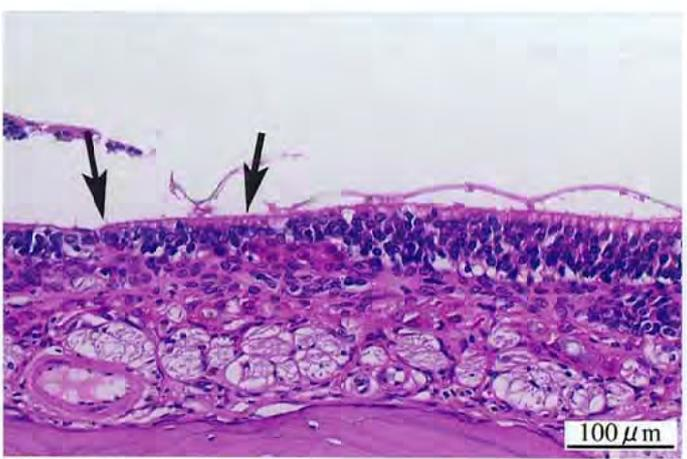

Photograph 12  
Nasal cavity: atrophy of olfactory epithelium (Arrows)  
Rat, Female, 80 ppm, Animal No. 0457-2144 (H&E)



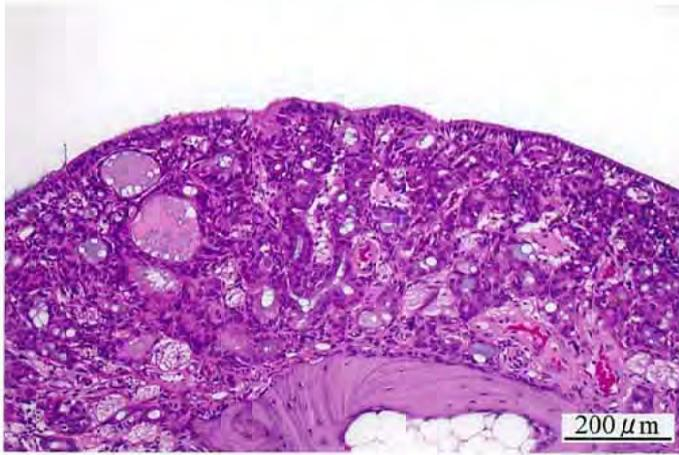

Photograph 13

Nasal cavity: Hyperplasia of submucosal gland

Rat, Male, 500 ppm, Animal No. 0457-1304 (H&E)