アセト酢酸メチルのラットを用いた
経口投与によるがん原性試験（混水試験）報告書

試験番号：0448

PHOTOGRAPHS



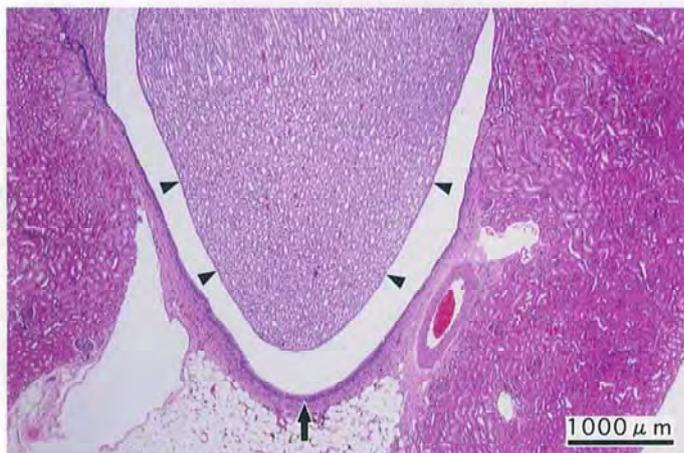

Photograph 1
Kidney: Normal
Papilla (Arrow-heads)
Urothelium of the pelvis (Arrow)
Rat, Female, Control, Animal No. 0448-2001 (H&E)



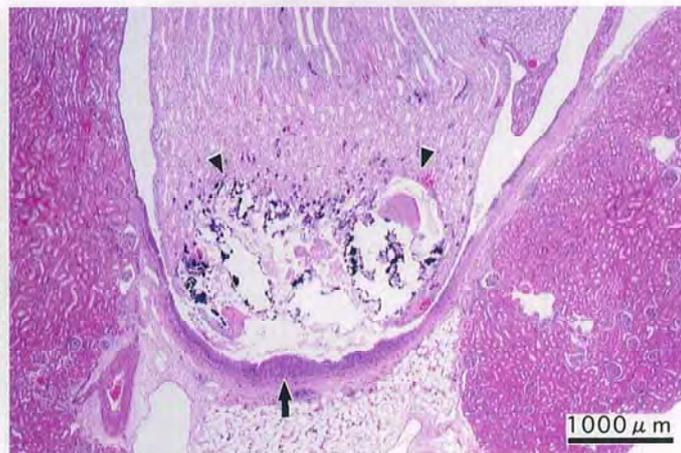

Photograph 2
Kidney
Papillary necrosis (Arrow-heads)
Urothelial hyperplasia of the pelvis (Arrow)
Rat, Female, 20000 ppm, Animal No. 0448-2306 (H&E)