2,4-ジクロロ-1-ニトロベンゼンのラットを用いた
経口投与によるがん原性試験(混餌試験)報告書

試験番号：0421

PHOTOGRAPHS



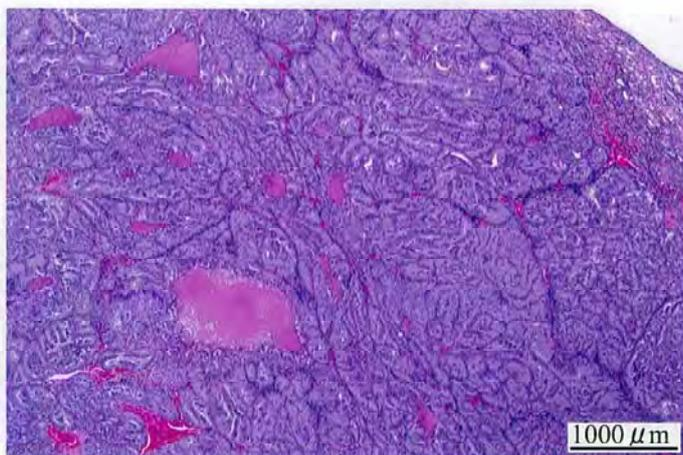

Photograph 1
Kidney: Renal cell carcinoma
Rat, Male, 3000 ppm, Animal No. 0421-1309 (H&E)



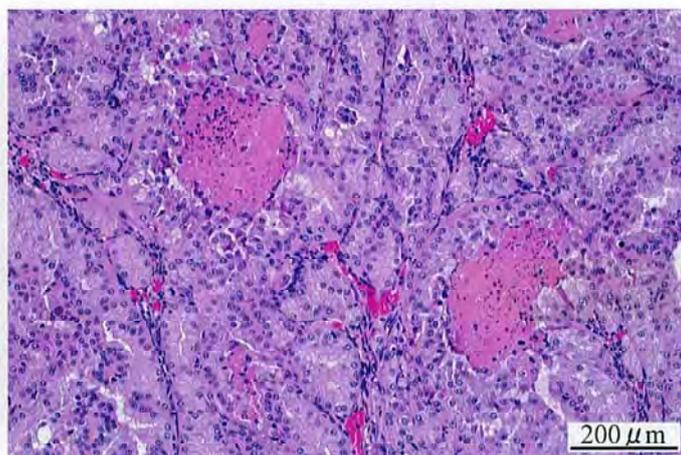

Photograph 2
Kidney: Renal cell carcinoma
Higher magnification of photograph 1



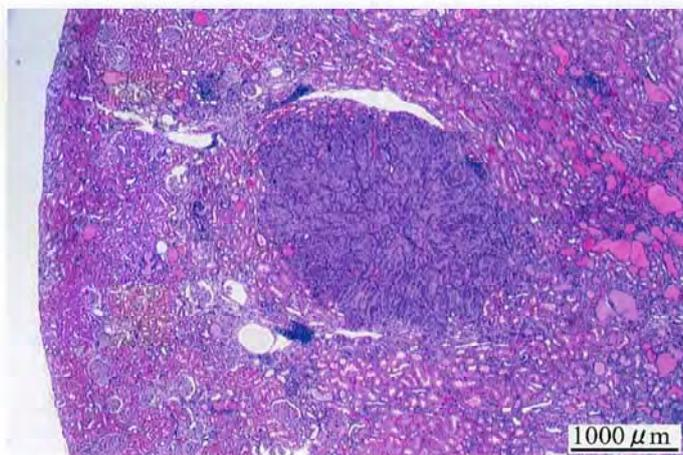

Photograph 3
Kidney: Renal cell adenoma
Rat, Male, 3000 ppm, Animal No. 0421-1330 (H&E)



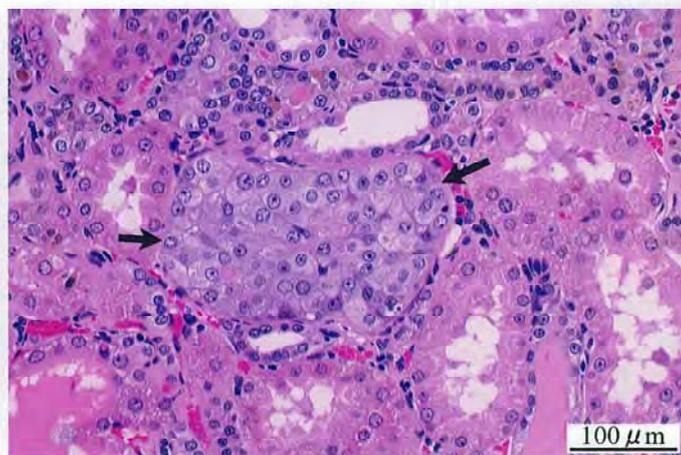

Photograph 4
Kidney: Atypical tubule hyperplasia (Arrows)
Rat, Male, 1500 ppm, Animal No. 0421-1201 (H&E)



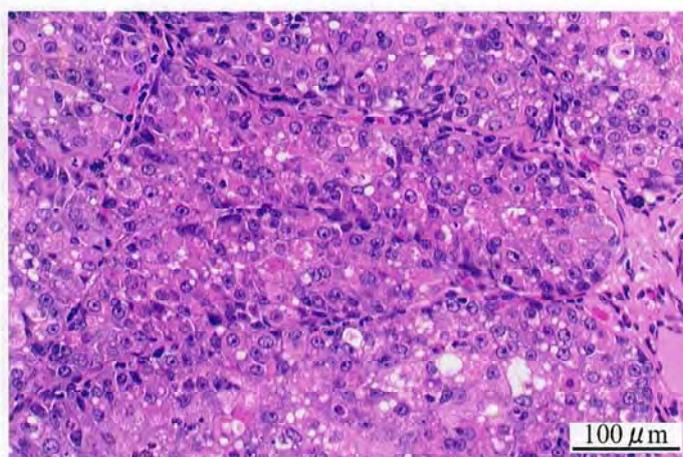

Photograph 5
Preputial gland: Adenoma
Rat, Male, 3000 ppm, Animal No. 0421-1323 (H&E)