1-ブロモ-3-クロロプロバンのマウスを用いた
吸入によるがん原性試験報告書

試験番号：0418

PHOTOGRAPHS



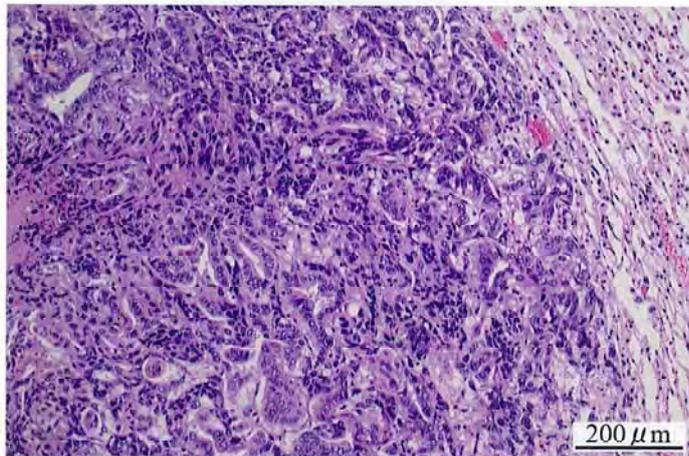

Photograph 1
Lung: Bronchiolar-alveolar carcinoma
Mouse, Male, 400 ppm, Animal No. 0418-1347 (H&E)



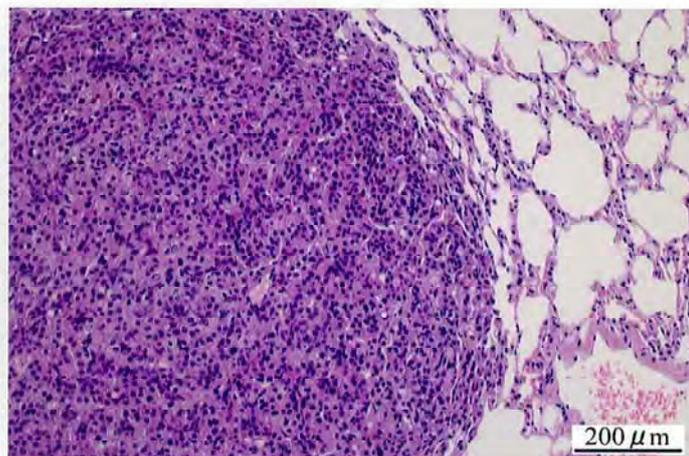

Photograph 2
Lung: Bronchiolar-alveolar adenoma
Mouse, Male, 400 ppm, Animal No. 0418-1326 (H&E)



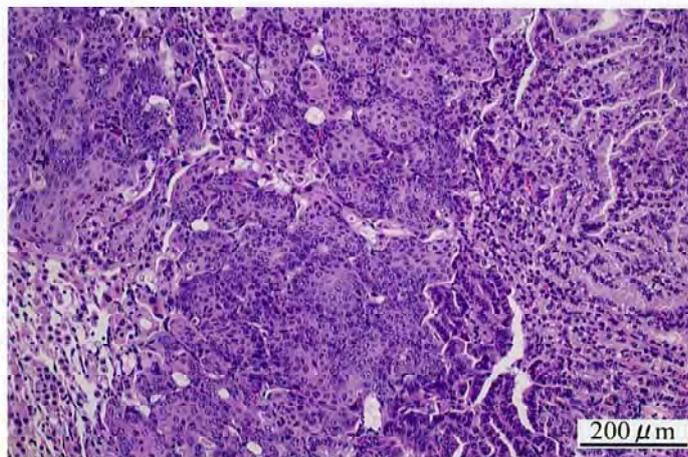

Photograph 3
Lung: Adenosquamous carcinoma
Mouse, Male, 400 ppm, Animal No. 0418-1342 (H&E)



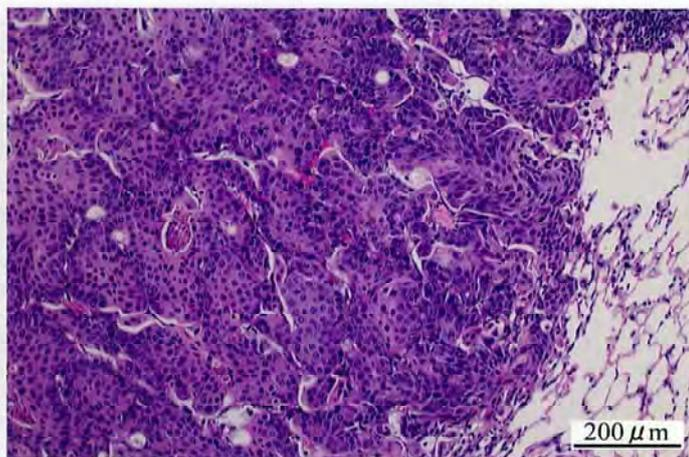

Photograph 4
Lung: Squamous cell carcinoma
Mouse, Male, 100 ppm, Animal No. 0418-1206 (H&E)



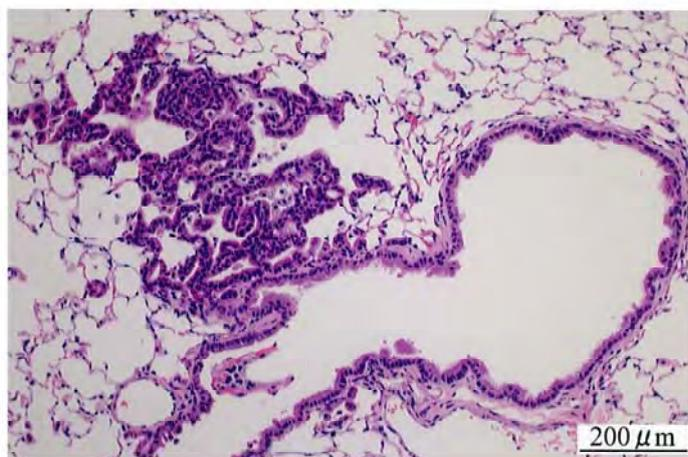

Photograph 5
Lung: Bronchiolar-alveolar cell hyperplasia (Bronchiolar type)
Mouse, Male, 400 ppm, Animal No. 0418-1339 (H&E)



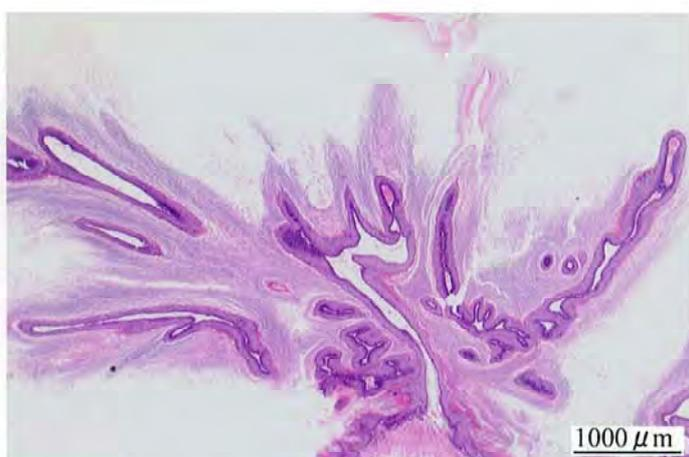

Photograph 6
Forestomach: Squamous cell papilloma
Mouse, Male, 400 ppm, Animal No. 0418-1305 (H&E)



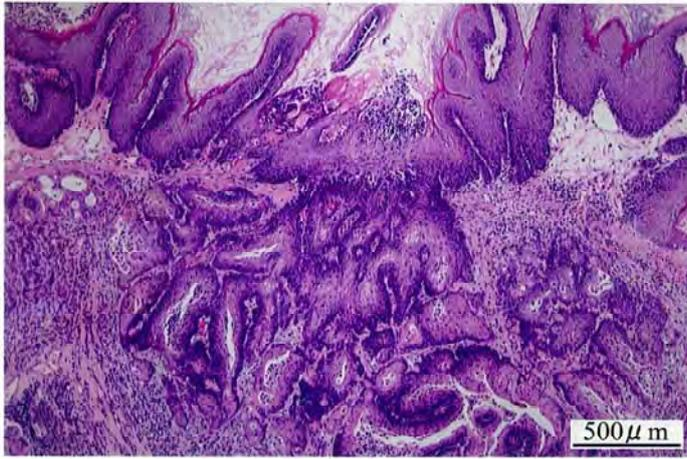

Photograph 7
Forestomach: Squamous cell carcinoma
Mouse, Female, 400 ppm, Animal No. 0418-2318 (H&E)



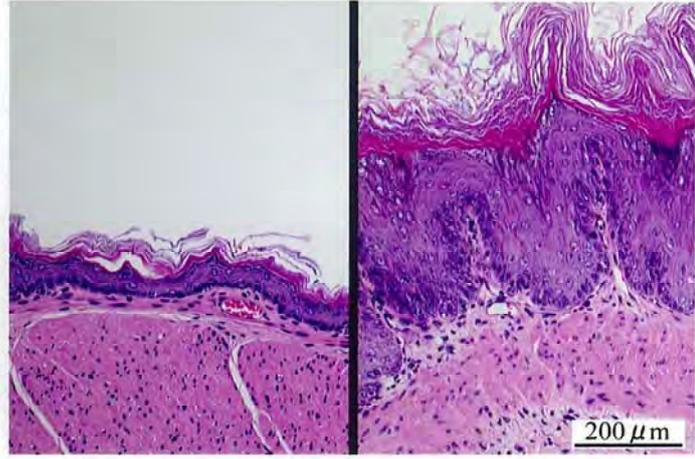

Photograph 8
Left: Forestomach: Normal
Mouse, Female, Control, Animal No. 0418-2002 (H&E)
Right: Forestomach: Squamous cell hyperplasia
Mouse, Female, 400 ppm, Animal No. 0418-2302 (H&E)



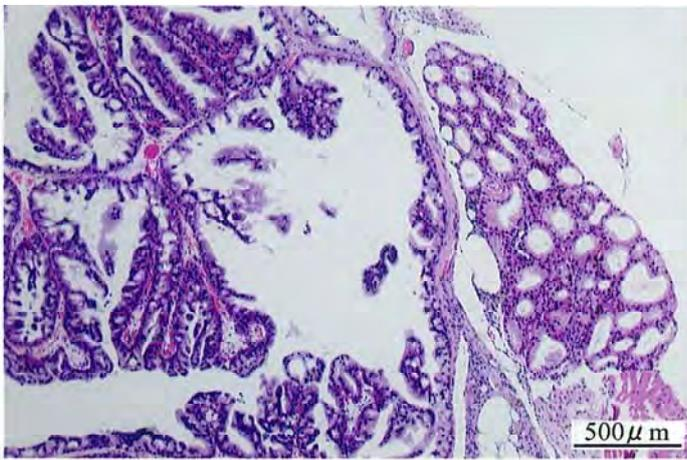

Photograph 9
Harderian gland: Adenoma
Mouse, Male, 400 ppm, Animal No. 0418-1305 (H&E)



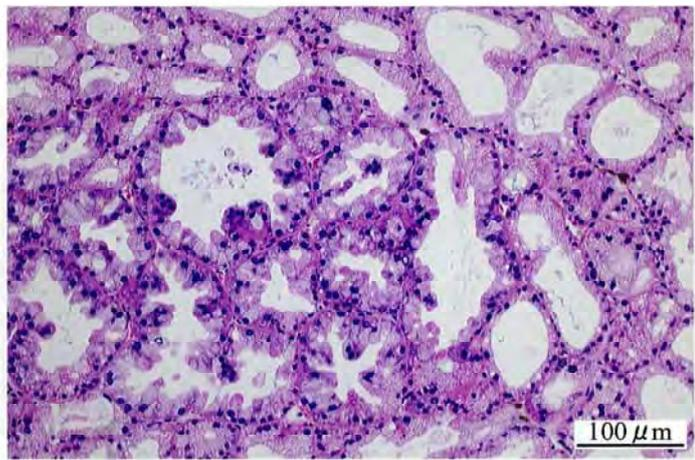

Photograph 10
Harderian gland: Hyperplasia
Mouse, Male, 400 ppm, Animal No. 0418-1306 (H&E)