

クロトンアルデヒドのラットを用いた
吸入によるがん原性試験報告書

試験番号 0318

PHOTOGRAPHS

PHOTOGRAPHS

- PHOTOGRAPH 1 NASAL CAVITY :
ADENOMA (Low Magnification)
MALE, 6ppm, ANIMAL No. 0318-1231 (H&E)
- PHOTOGRAPH 2 NASAL CAVITY :
ADENOMA (High Magnification)
MALE, 6ppm, ANIMAL No. 0318-1231 (H&E)
- PHOTOGRAPH 3 NASAL CAVITY :
RHABDOMYOSARCOMA (Low Magnification)
MALE, 12ppm, ANIMAL No. 0318-1314 (H&E)
- PHOTOGRAPH 4 NASAL CAVITY :
RHABDOMYOSARCOMA (High Magnification)
MALE, 12ppm, ANIMAL No. 0318-1314 (H&E)
- PHOTOGRAPH 5 NASAL CAVITY (LEVEL 1, NASAL SEPTUM) :
NORMAL RESPIRATORY EPITHELIUM
MALE, CONTROL, ANIMAL No. 0318-1001 (H&E)
- PHOTOGRAPH 6 NASAL CAVITY (LEVEL 1, NASAL SEPTUM) :
HYPERPLASIA AND INFLAMMATION OF THE
RESPIRATORY EPITHELIUM
MALE, 12ppm, ANIMAL No. 0318-1316 (H&E)
- PHOTOGRAPH 7 NASAL CAVITY (LEVEL 1, NASAL SEPTUM) :
SQUAMOUS CELL METAPLASIA OF RESPIRATORY
EPITHELIUM
MALE, 12ppm, ANIMAL No. 0318-1316 (H&E)
- PHOTOGRAPH 8 NASAL CAVITY (LEVEL 1, NASAL SEPTUM) :
SQUAMOUS CELL HYPERPLASIA
MALE, 12ppm, ANIMAL No. 0318-1316 (H&E)

- PHOTOGRAPH 9 NASAL CAVITY (LEVEL 3, NASAL SEPTUM) :
NORMAL OLFACTORY EPITHELIUM
MALE, CONTROL, ANIMAL No. 0318-1001 (H&E)
- PHOTOGRAPH 10 NASAL CAVITY (LEVEL 3, NASAL SEPTUM) :
ATROPHY OF THE OLFACTORY EPITHELIUM
FEMALE, 12ppm, ANIMAL No. 0318-2315 (H&E)
- PHOTOGRAPH 11 NASAL CAVITY (LEVEL 3, ETHMOTURBINATE) :
RESPIRATORY METAPLASIA OF THE OLFACTORY
EPITHELIUM
MALE, 12ppm, ANIMAL No. 0318-1323 (H&E)
- PHOTOGRAPH 12 NASAL CAVITY (LEVEL 2, NASAL SEPTUM) :
IHFLAMMATION ; FOREIGN BODY
MALE, 12ppm, ANIMAL No. 0318-1334 (H&E)



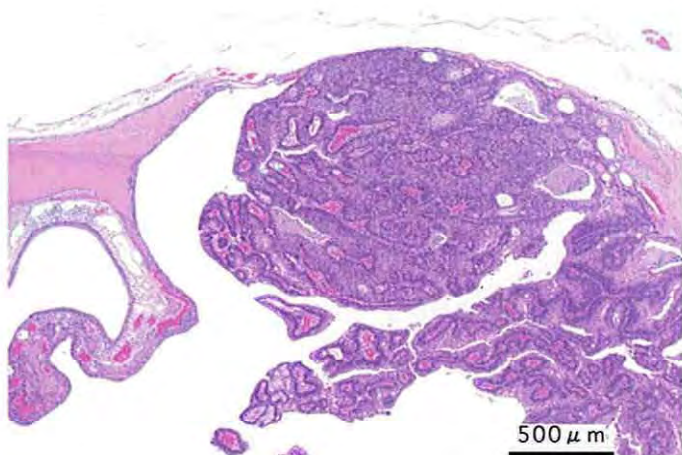

PHOTOGRAPH. 1



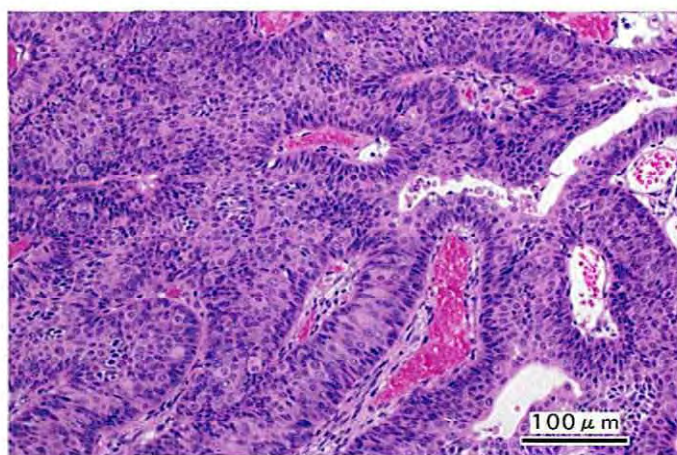

PHOTOGRAPH. 2



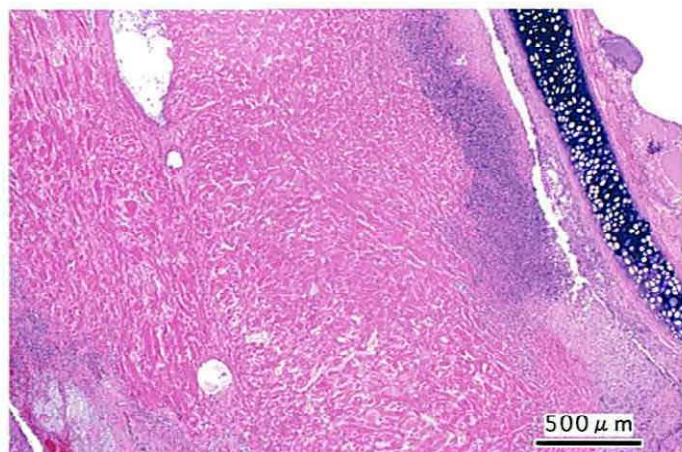

PHOTOGRAPH. 3



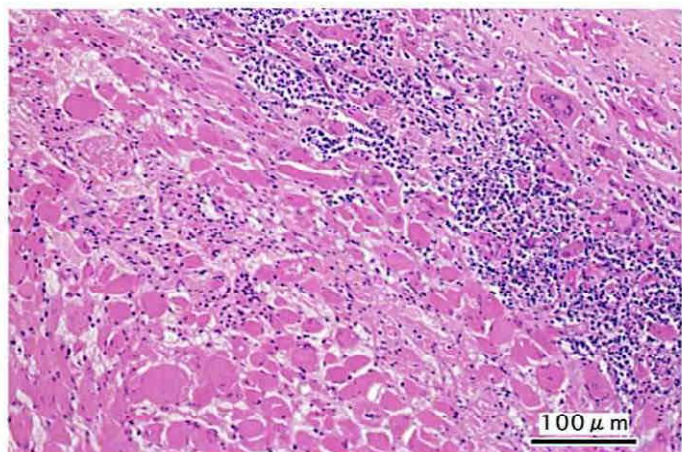

PHOTOGRAPH. 4



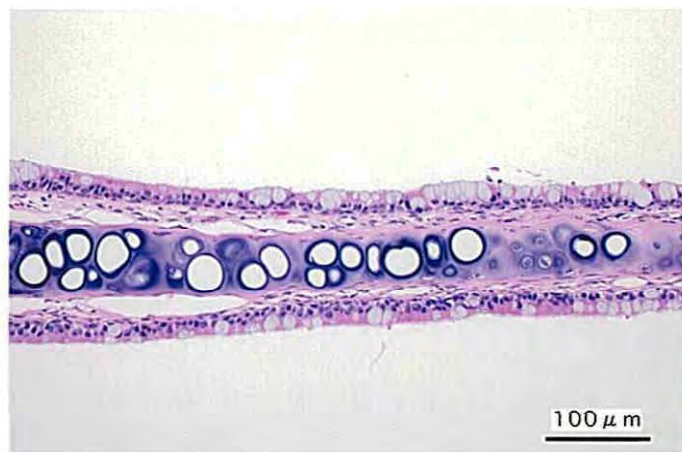

PHOTOGRAPH. 5

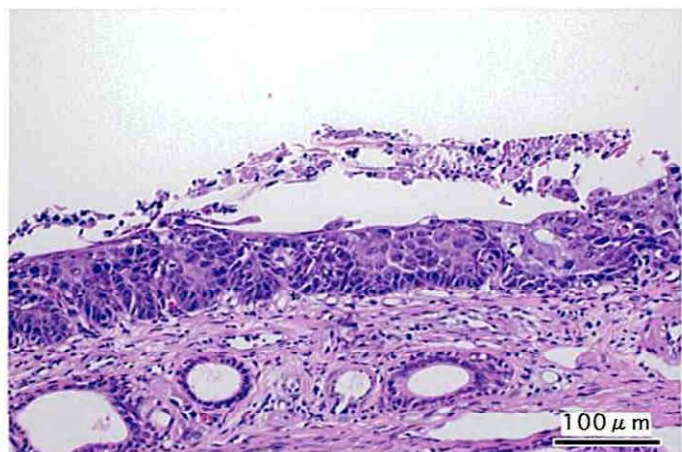

PHOTOGRAPH. 6



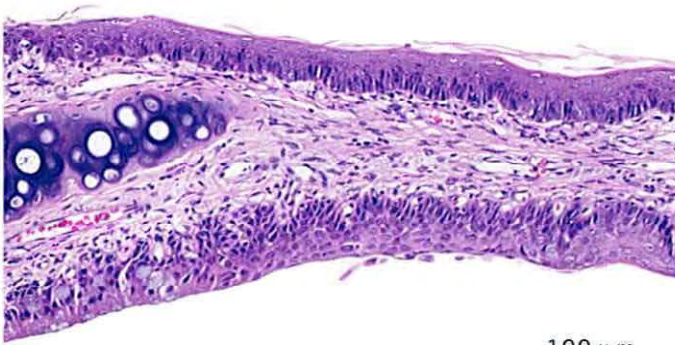

100 μ m

PHOTOGRAPH. 7



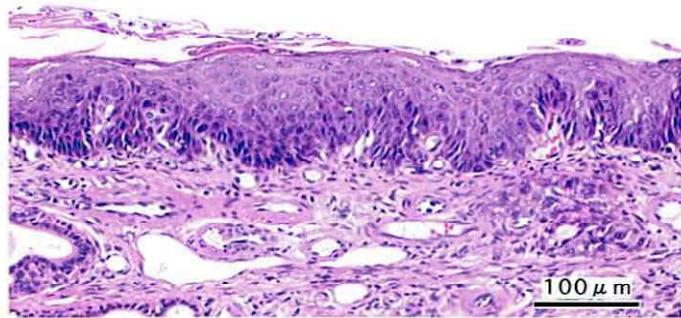

100 μ m

PHOTOGRAPH. 8



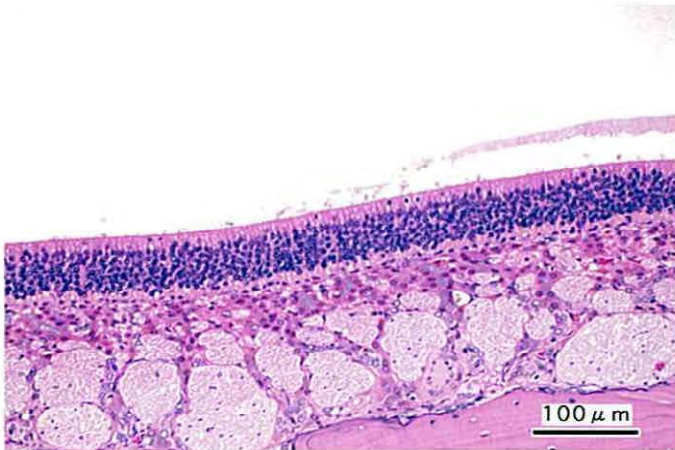

100 μ m

PHOTOGRAPH. 9



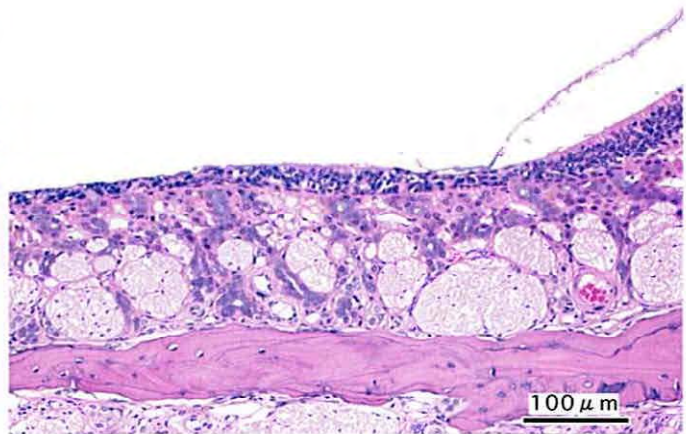

100 μ m

PHOTOGRAPH. 10



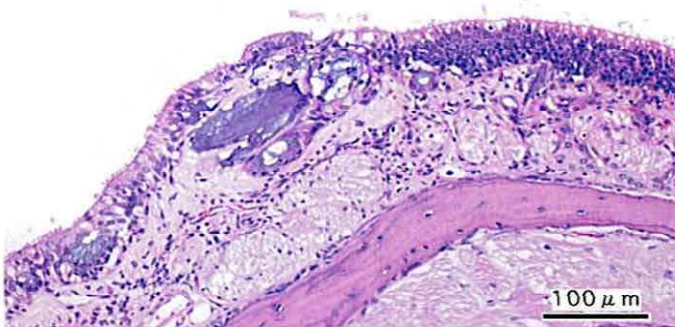

100 μ m

PHOTOGRAPH. 11



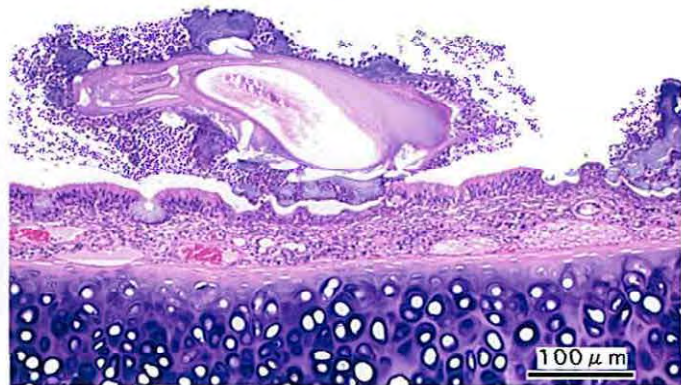

100 μ m

PHOTOGRAPH. 12