

4-(1,1,3,3-テトラメチルブチル)フェノールの rasH2 マウスを用いた
強制経口投与による中期がん原性試験報告書

試験番号 : 0900, 0901

PHOTOGRAPHS



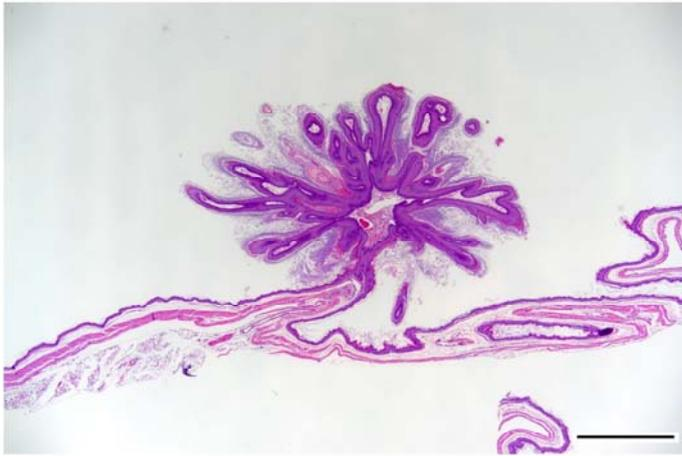

Photograph 1
Forestomach: Squamous cell papilloma
Mouse, Male, 200 mg/kg, Animal No. 0900-1325 (H&E)
Bar: 1000 μ m



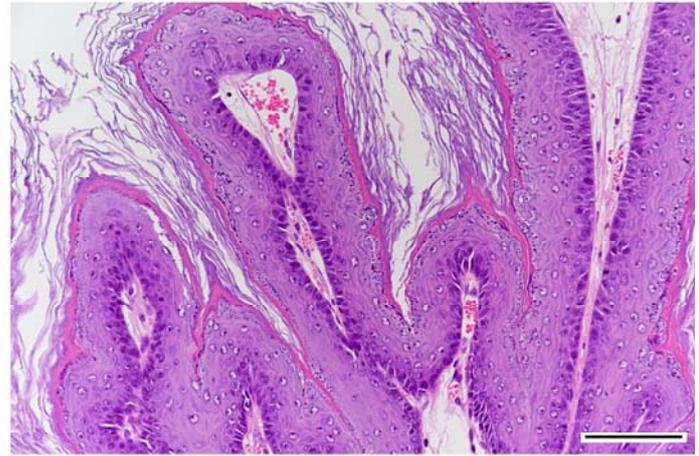

Photograph 2
High magnification of photograph 1
Bar: 100 μ m



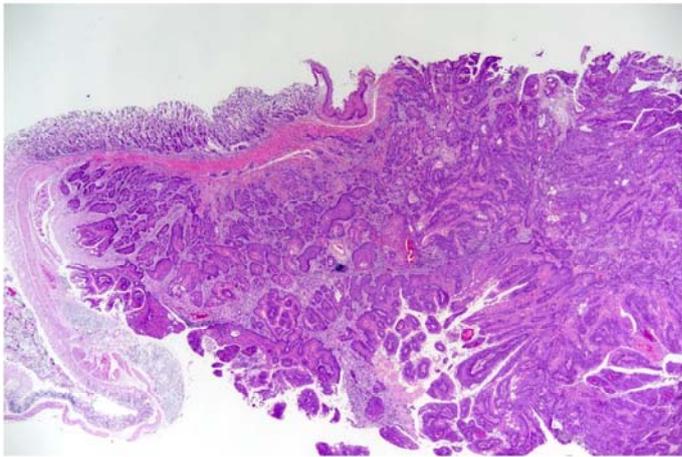

Photograph 3
Forestomach: Squamous cell carcinoma
Mouse, Male, 200 mg/kg, Animal No. 0900-1323 (H&E)
Bar: 1000 μ m



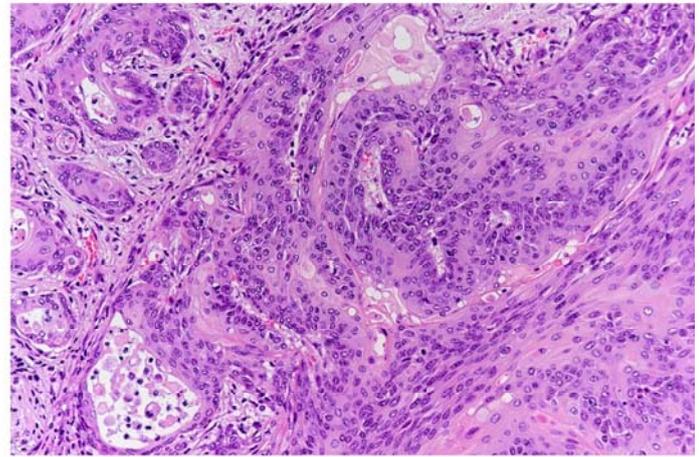

Photograph 4
High magnification of photograph 3
Bar: 100 μ m



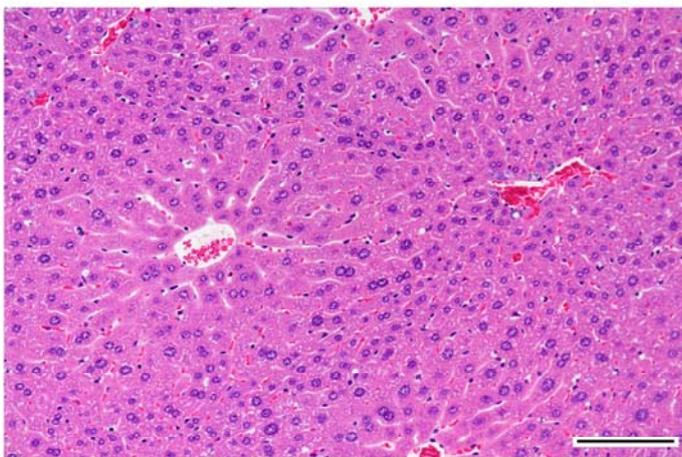

Photograph 5
Liver: Hepatocellular hypertrophy: central
Mouse, Male, 200 mg/kg, Animal No. 0900-1310 (H&E)
Bar: 100 μ m



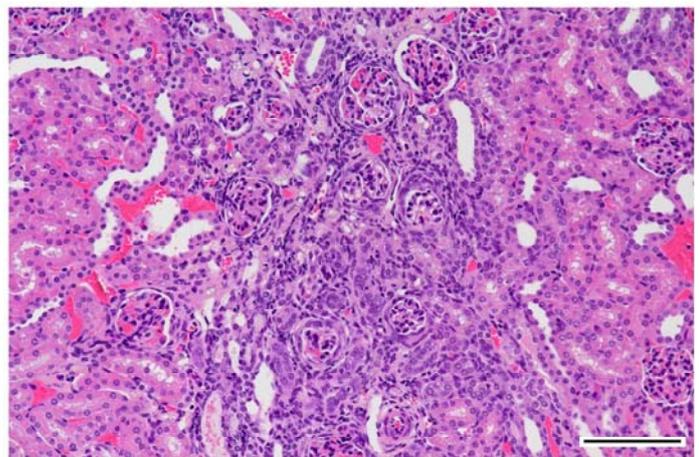

Photograph 6
Kidney: Chronic nephritis
Mouse, Female, 200 mg/kg, Animal No. 0901-2302 (H&E)
Bar: 100 μ m



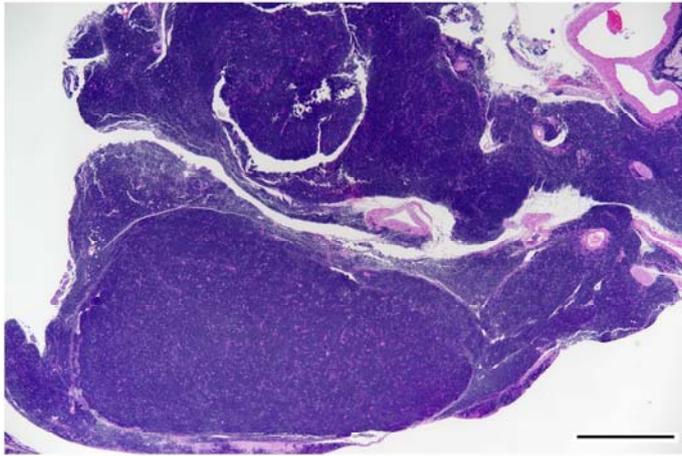

Photograph 7
Thymus: Malignant lymphoma
Mouse, Male, Positive control, Animal No. 0900-1401 (H&E)
Bar: 1000 μ m



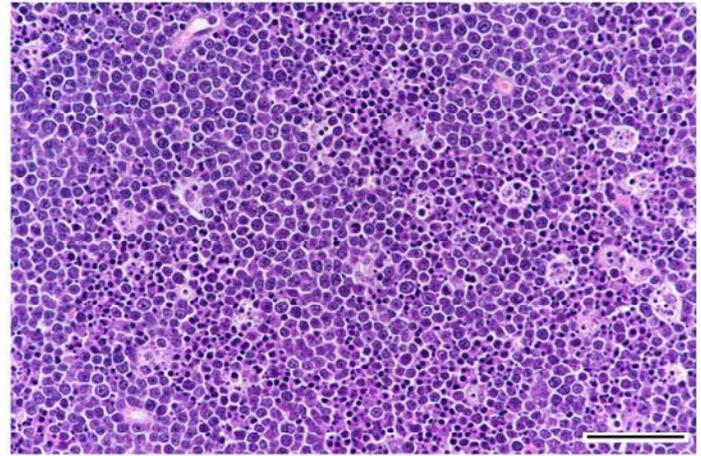

Photograph 8
High magnification of photograph 7
Bar: 50 μ m



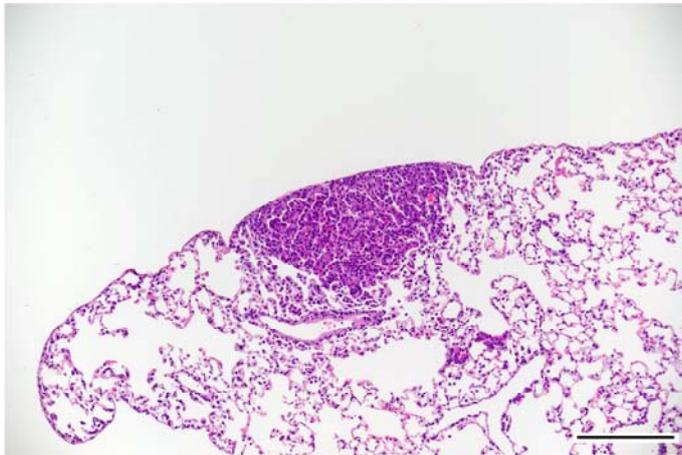

Photograph 9
Lung: Bronchiolar-alveolar adenoma
Mouse, Male, Positive control, Animal No. 0900-1412 (H&E)
Bar: 200 μ m



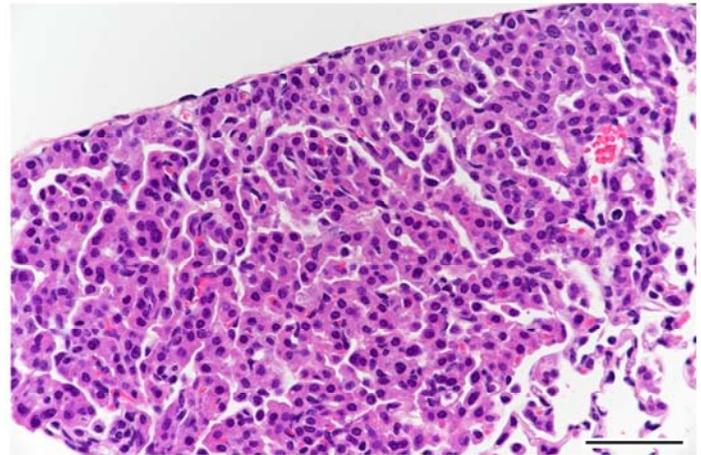

Photograph 10
High magnification of photograph 9
Bar: 50 μ m



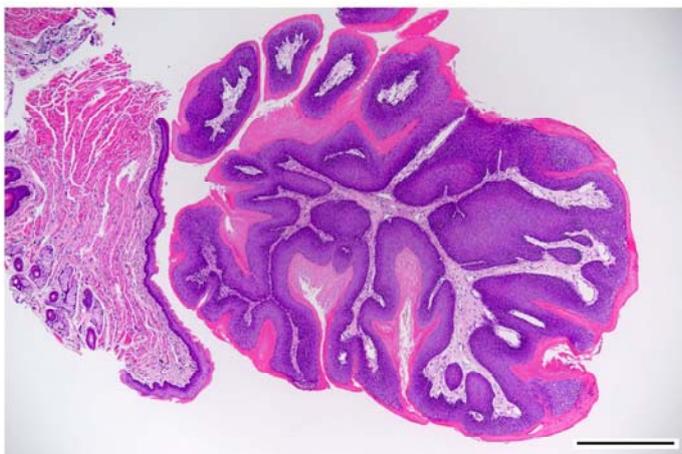

Photograph 11
Skin: Squamous cell papilloma
Mouse, Male, Positive control, Animal No. 0900-1411 (H&E)
Bar: 500 μ m



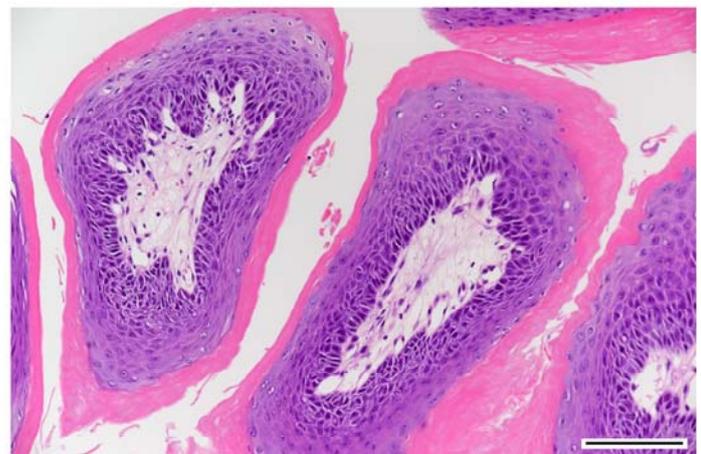

Photograph 12
High magnification of photograph 11
Bar: 100 μ m